Hanna Al-Makhamreh, MD.FACC Associate Professor of Cardiology University of Jordan

### Introduction:

- The pericardium is a fibroelastic sac made up of visceral and parietal layers separated by a space, the pericardial cavity.
- In healthy individuals, the pericardial cavity contains 15-50 mL of an ultrafiltrate of plasma.

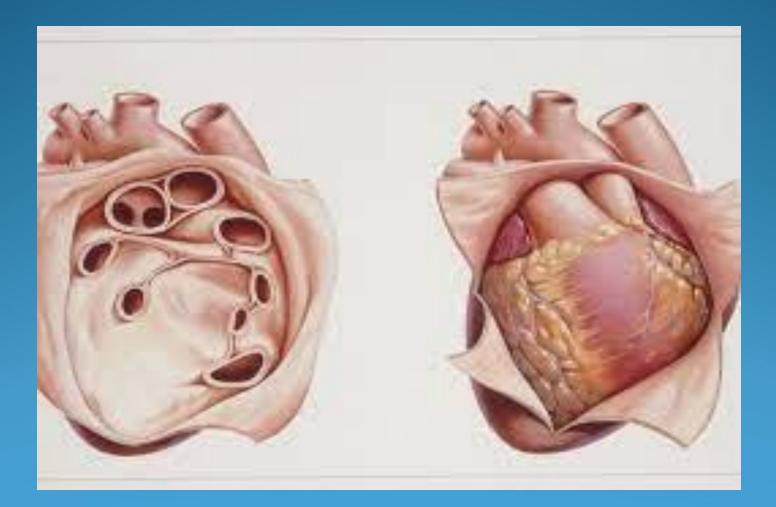

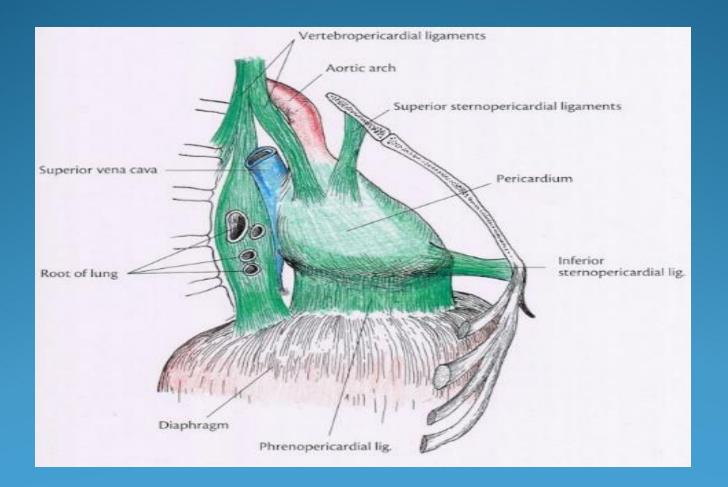

### Function

• The pericardium acts as mechanical protection for the heart and big vessels, anchoring the heart in the mediastinum and lubrication to reduce friction between the heart and the surrounding structures

- Acute pericarditis refers to inflammation of the pericardial sac.
- The term myopericarditis, or perimyocarditis, is used for cases of acute pericarditis that also demonstrate myocardial inflammation.

- Most cases of acute pericarditis are considered of possible or confirmed viral origin, although the exact etiology of most cases remains undetermined following a traditional diagnostic approach.
- Acute pericarditis is a common disorder in several clinical settings, where it may be the first manifestation of an underlying systemic disease or may represent an isolated process.

### ETIOLOGY

#### Major causes of pericardial disease

#### Idiopathic

In most case series, the majority of patients are not found to have an identifiable cause of pericardial disease. Frequently such cases are presumed to have a viral or autoimmune etiology.

#### Infections

A. Viral - Coxsackievirus, echovirus, adenovirus, EBV, CMV, influenza, varicella, rubella, HIV, hepatitis B, mumps, parvovirus B19, vaccina (smallpox vaccination)

B. Bacterial - Staphylococcus, Streptococcus, pneumococcus, Haemophilus, Neisseria (gonorrhoeae or meningitidis), Chlamydia (psittaci or trachomatis), Legionella, tuberculosis, Salmonella, Lyme disease

#### C. Mycoplasma

D. Fungal - Histoplasmosis, aspergillosis, blastomycosis, coccidiodomycosis, actinomycosis, nocardia, candida

E. Parasitic - Echinococcus, amebiasis, toxoplasmosis

F. Infective endocarditis with valve ring abscess

#### Radiation

Neoplasm

A. Metastatic - Lung or breast cancer, Hodgkin's disease, leukemia, melanoma

B. Primary - Rhabdomyosarcoma, teratoma, fibroma, lipoma, leiomyoma, angioma

C. Paraneoplastic

#### Cardiac

A. Early infarction pericarditis

B. Late postcardiac injury syndrome (Dressler's syndrome), also seen in other settings (eg, post-myocardial infarction and post-cardiac surgery)

C. Myocarditis

D. Dissecting aortic aneurysm

#### Trauma

A. Blunt

B. Penetrating

C. Iatrogenic - Catheter and pacemaker perforations, cardiopulmonary resuscitation, post-thoracic surgery

#### Autoimmune

A. Rheumatic diseases - Including lupus, rheumatoid arthritis, vasculitis, scleroderma, mixed connective disease

B. Other - Wegener's granulomatosis, polyarteritis nodosa, sarcoidosis, inflammatory bowel disease (Crohn's, ulcerative colitis), Whipple's, giant cell arteritis, Behcet's disease, rheumatic fever

#### Drugs

A. Procainamide, isoniazid, or hydralazine as part of drug-induced lupus

B. Other - Cromolyn sodium, dantrolene, methysergide, anticoagulants, thrombolytics, phenytoin, penicillin, phenylbutazone, doxorubicin

#### Metabolic

A. Hypothyroidism - Primarily pericardial effusion

#### B. Uremia

C. Ovarian hyperstimulation syndrome

Adapted from: Shabetai R. Diseases of the pericardium. In: Hurst's The Heart, 8th ed, Schlant RC, Alexander RW, et al (Eds).

### • <u>Clinical presentation:</u>

- Acute pericarditis can present in a variety of ways, depending on the underlying etiology.
- Patients with an infectious etiology may present with signs and symptoms of systemic infection such as fever and leukocytosis.
- Viral etiologies in particular may be preceded by "flu-like" respiratory or gastrointestinal symptoms.

### Presentation

- Chest pain typically sharp and pleuritic, improved by sitting up and leaning forward.
- Pericardial friction rub a superficial scratchy or squeaking sound best heard with the diaphragm of the stethoscope over the left sternal border.
- Electrocardiogram (ECG) changes new widespread ST elevation or PR depression
- Pericardial effusion.

### • I-Chest pain:

- The vast majority of patients with acute pericarditis present with chest pain (>95% of cases).
- Chest pain that results from acute pericarditis is typically fairly sudden in onset and occurs over the anterior chest.
- Unlike pain from myocardial ischemia, chest pain due to pericarditis is most often sharp and pleuritic in nature, with exacerbation by inspiration or coughing.

- One of the most distinct features is the <u>tendency for a</u> <u>decrease in intensity when the patient sits up and leans</u> <u>forward.</u>
- This position (seated, leaning forward) tends to reduce pressure on the parietal pericardium, particularly with inspiration, and may also allow for splinting of the diaphragm.

### • <u>II-Pericardial friction rub:</u>

- The presence of a pericardial friction rub on physical examination is highly specific for acute pericarditis.
- Pericardial friction rubs, which occur during the maximal movement of the heart within its pericardial sac, are said to be generated by friction between the two inflamed layers of the pericardium.

- Pericardial rubs have a superficial scratchy or squeaking quality that is best heard with the <u>diaphragm</u> of the stethoscope.
- They may be localized or widespread, but are usually loudest over the left sternal border.

# ECG

#### III-Electrocardiogram:

• Changes in the electrocardiogram (ECG) in patients with acute pericarditis signify inflammation of the epicardium, since the parietal pericardium itself is electrically inert.

## ECG

- The typical progression of ECG changes in patients with acute pericarditis is described below:
- Stage 1, seen in the <u>first hours to days</u>, is characterized by diffuse ST elevation (typically concave up) with reciprocal ST depression in leads aVR and V1.
- There is also an atrial current of injury, reflected by elevation of the PR segment in lead aVR and depression of the PR segment in other leads.

# ECG

- Stage 2, typically seen in the first week, is characterized by normalization of the ST and PR segments.
- Stage 3, is characterized by the development of diffuse T wave inversions, generally <u>after</u> the ST segments have become isoelectric.
- Stage 4, is represented by normalization of the ECG or indefinite persistence of T wave inversions ("chronic" pericarditis).

#### Normal ECG

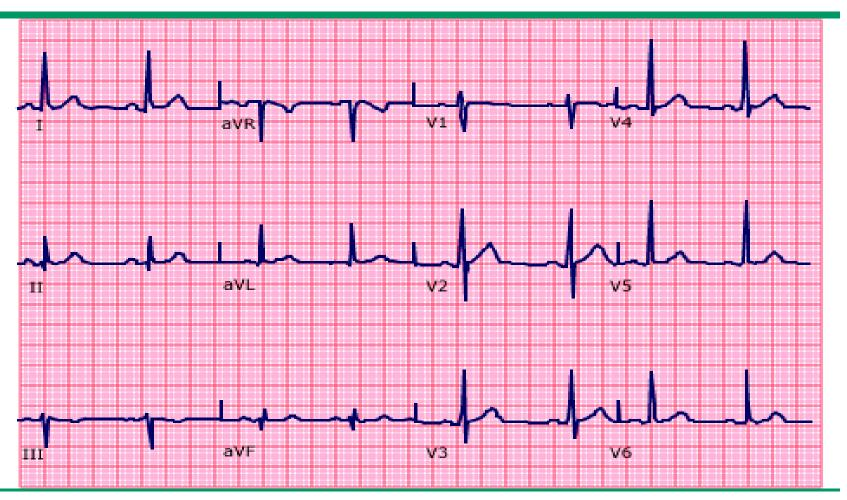

Normal sinus rhythm at a rate of 71 beats/min, a P wave axis of 45°, and a PR interval of 0.15 sec. *Courtesy of Morton Arnsdorf, MD.* 



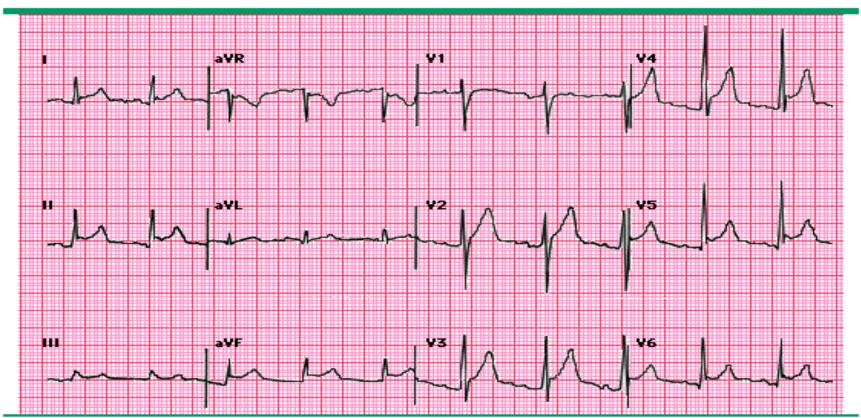

Electrocardiogram in acute pericarditis showing diffuse upsloping ST segment elevations seen best here in leads II, III, aVF, and V2 to V6. There is also subtle PR segment deviation (positive in aVR, negative in most other leads). ST segment elevation is due to a ventricular current of injury associated with epicardial inflammation; similarly, the PR segment changes are due to an atrial current of injury which, in pericarditis, typically displaces the PR segment upward in lead aVR and downward in most other leads. *Courtesy of Ary Goldberger, MD.* 



Characteristic	Pericardial Pain	Myocardial Ischemic Pain	
Quality	Sharp, pleuritic	Pressure, heaviness, tightness, constricting	
Location	Left precordial or retrosternal	Retrosternal	
Radiation pattern	Left trapezius ridge	Left shoulder, left arm	
Duration	Hours or days	1-15 minutes (angina)	
		>20 minutes (unstable angina)	
		Hours (myocardial infarction)	
Relation to exercise	Unrelated	Related (stable angina)	
		Unrelated (unstable angina or myocardial infarction)	
Relation to position	Relieved by leaning forward	Unrelated	
	Aggravated by assuming a recumbent position		
ECG findings	Initial ECG changes that accompany onset of chest pain: ST-segment elevation that is upwardly concave and diffuse (occurs in all leads except aVR and V <sub>1</sub> )	ST-segment elevation is downwardly concave and localized; or ST-segment depression	
	T waves invert after ST-segment elevation resolves and not associated with loss of R-wave voltage or Q waves (occurs several days after onset of chest pain)	T waves invert while ST-segment elevation is present. May be associated with loss of R-wave voltage or appearance of Q waves	
	PR-segment depression present in 80% (occurs in all limb and precordial leads except aVR); reciprocal PR-segment elevation may occur in aVR	PR-segment depression rarely present	
	Q waves absent	Q waves may be present	
Echocardiographic findings	No left ventricular regional wall motion abnormality	Left ventricular regional wall motion abnormality in distribution of coronary artery	

# Diagnosis

- Echocardiography is often normal in patients with the clinical syndrome of acute pericarditis unless there is an associated pericardial effusion.
- Chest radiography is typically normal in patients with acute pericarditis. Although patients with a substantial pericardial effusion may exhibit an enlarged cardiac silhouette with clear lung fields.

## Diagnosis

- Acute pericarditis may be associated with increases in serum biomarkers of myocardial injury such as cardiac troponin or MB fraction of creatine kinase.
- Since pericarditis is an inflammatory disease, laboratory signs of inflammation are common in patients with acute pericarditis.
- These include elevations in the white blood cell count, erythrocyte sedimentation rate, and serum C-reactive protein concentration.

#### Diagnostic criteria for acute pericarditis and myopericarditis in the clinical setting

#### Acute pericarditis (at least 2 criteria of 4 should be present)\*:

- 1. Typical chest pain
- 2. Pericardial friction rub
- 3. Suggestive ECG changes (typically widespread ST segment elevation)
- 4. New or worsening pericardial effusion

#### Myopericarditis:

1. Definite diagnosis of acute pericarditis, PLUS

2. Suggestive symptoms (dyspnea, palpitations, or chest pain) and ECG abnormalities beyond normal variants, not documented previously (ST/T abnormalities, supraventricular or ventricular tachycardia or frequent ectopy, atrioventricular block), **OR** focal or diffuse depressed LV function of uncertain age by an imaging study

3. Absence of evidence of any other cause

4. One of the following features: evidence of elevated cardiac enzymes (creatine kinase-MB fraction, or troponin I or T), **OR** new onset of focal or diffuse depressed LV function by an imaging study, **OR** abnormal imaging consistent with myocarditis (MRI with gadolinium, gallium-67 scanning, antimyosin antibody scanning)

#### Case definitions for myopericarditis include:

Suspected myopericarditis: criteria 1 plus 2 and 3

Probable myopericarditis: criteria 1, 2, 3, and 4

**Confirmed myopericarditis**<sup>1</sup>: histopathologic evidence of myocarditis by endomyocardial biopsy or on autopsy

\* Pericardial effusion confirms the clinical diagnosis but its absence does not exclude it.

In clinical practice a confirmed diagnosis would require an endomyocardial biopsy that is not warranted in self-limited cases with predominant pericarditis.

Reproduced with permission from: Imazio M, Trinchero R. Triage and management of acute pericarditis. Int J Cardiol 2006, doi:10.1016/j.ijcard.2006.07.100. Copyright © 2006 Elsevier.

#### **UpToDate**<sup>®</sup>

 In cases of pericarditis due to an identifiable cause (eg, bacterial infection or malignancy, autoimmune), management is focused upon the underlying disorder and, if necessary, drainage of an associated pericardial effusion percutaneously or surgically.

- For most patients with acute idiopathic or viral pericarditis, combination therapy with colchicine plus NSAIDs rather than NSAIDs alone.
- This is based upon a reduced rate of recurrent pericarditis and a low incidence of side effects with colchicine.

- In patients with acute pericarditis following an MI, aspirin plus colchicine rather than another NSAID plus colchicine
- This is principally due to the possibility that other NSAIDs may interfere with healing and scar formation.
- Although the evidence of potential harm from glucocorticoids and NSAIDs other than aspirin is modest, there is no evidence that these medications improve outcomes.

 For these reasons glucocorticoids and NSAIDs other than aspirin should generally be <u>AVOIDED</u> in patients with acute pericarditis following an acute MI.

### Steroids

- pericarditis due to connective tissue disease, autoreactive (immune-mediated) pericarditis, uremic pericarditis not responding to dialysis, and to patients who have contraindications to NSAID therapy.
- Glucocorticoid therapy is also used for patients with idiopathic or viral pericarditis that is refractory to combination therapy with NSAIDs and colchicine.

### **Recurrent Pericarditis**

- Recurrent pericarditis may occur in up to 30% of patients after an initial episode of acute pericarditis. Treatment should consist of an NSAID, typically with a 2- to 4-week taper after the resolution of symptoms, along with at least 6 months of colchicine (with weight-adjusted dosing).
- Steroids
- Anti-interleukin 1 therapy (e.g., anakinra and rilonacept)

Azathioprine, methotrexate, mycophenolate mofetil, and intravenous immunoglobulins.

#### Drug therapy in acute pericarditis

Drug	Dose	Duration of therapy	Tapering	
For initial combination treatment of most patients:				
Ibuprofen	400 to 800 mg three times daily	1 to 2 weeks	Decrease the dose weekly	
OR				
Indomethacin	50 mg three times daily	1 to 2 weeks	Decrease the dose weekly	
PLUS				
Colchicine	0.5 mg two times daily	3 months	Usually not tapered	
For initial combination therapy of patients following myocardial infarction:				
Aspirin	650 to 1000 mg three times daily	1 to 2 weeks	Decrease the dose weekly	
PLUS				
Colchicine	0.5 mg two times daily	3 months	Usually not tapered	
For refractory cases or patients with a contraindication to NSAID therapy:				
Prednisone	0.2 to 0.5 mg/kg/day	2 weeks	Slow tapering, see text	
PLUS				
Colchicine	0.5 mg two times daily	3 months	Usually not performed	



**High Risk Features** 1-High fever (>38°C) 2-Subacute onset 3-Large pericardial effusion or tamponade 4-Lack of response to anti-inflammatory therapy after 1 week of treatment 5-Evidence for myocardial involvement Additional predictors of elevated risk include immunosuppression, oral anticoagulation, and trauma.

#### Initial clinical and echocardiographic evaluation of patients with suspected acute pericarditis

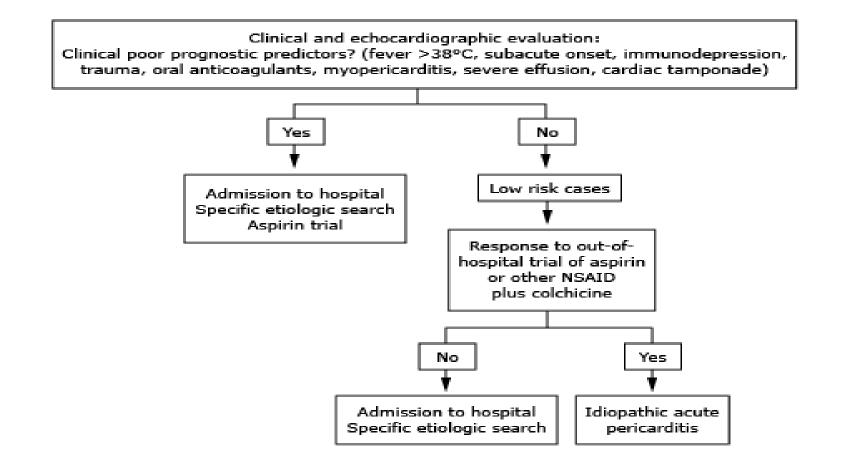

Reproduced with permission and modified from: Imazio, M, Demichelis, B, Parrini, I, et al. Day-hospital treatment of acute pericarditis: a management program for outpatient therapy. J Am Coll Cardiol 2004; 43:1042. Copyright © 2004 Elsevier.



#### Pericardial Effusion/Tamponade

Causes

- Trauma, uremia, anticoagulation, neoplasm, infection
- Clinical signs (Beck's triad, 1935)
  - Hypotension, JVD, muffled heart sounds
  - pulsus paradoxus
- ECG
  - Electrical alternans (beat to beat alteration in the amplitude of the QRS complex)
  - low voltage
- ECHO findings
  - Effusion
  - RV diastolic collapse (specific for tamponade)

### Tamponade

- Dyspnea
- Tachycardia
- JVD
- Hypotension
- Pulsus paradoxus >10 mm Hg supports dx

### Echo Findings:

- Effusion
- Diastolic collapse of right-sided chambers
- Increased respiratory variation of peak inflow velocities through TV and MV
- Dilated IVC without respire-phasic variation

#### Management

Hemodynamically stable: IVF, close monitoring, serial TTE, treat underlying cause

Unstable: -Aggressive IVF -Pericardiocentesis or surgery

-IABP for refractory hypotension -Minimize PEEP

#### Electrical alternans

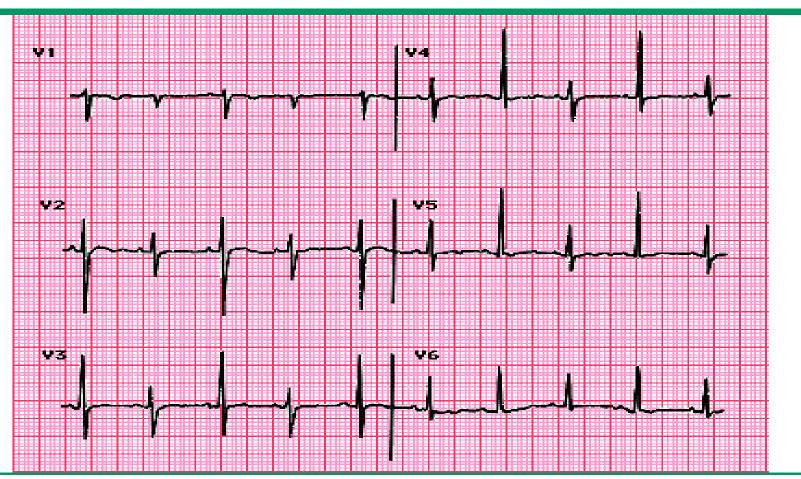

Sinus tachycardia with electrical alternans which is characterized by beat-to-beat alternation in the QRS appearance (best seen in leads V2 to V4). These findings are strongly suggestive of pericardial effusion, usually with cardiac tamponade. The alternating ECG pattern is related to backand-forth swinging motion of the heart in the pericardial fluid. *Courtesy of Ary Goldberger, MD.* 

#### UpToDate<sup>®</sup>

### Chest x-ray of a pericardial effusion

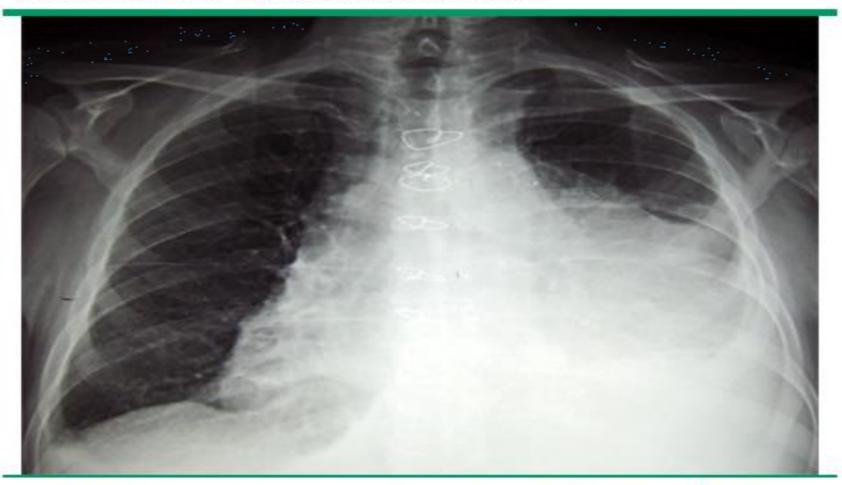

Cardiomegaly due to a massive pericardial effusion. At least 200 mL of pericardial fluid must accumulate before the cardiac silhouette enlarges.

Courtesy of Massimo Imazio, MD, FESC.



## **Subcostal view**



#### Effusion

LV

RV

RA

Effusion

LA

Pericardial effusion

Thoracic wall

Hub of needle angled approximately 15 degrees above skin

Apical area

Paraxiphoid area

- Thick dense fibrous obliteration with calcification of the pericardial sac encasing the heart
- limiting diastolic expansion and restricting cardiac output

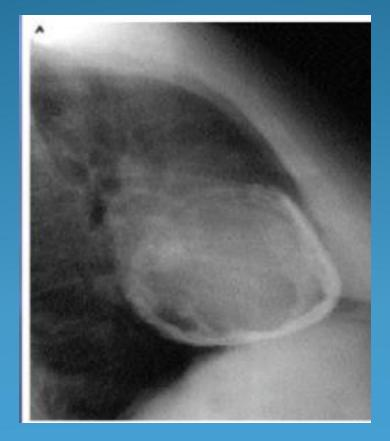

Absence of calcification does not r/o constrictive pericarditis

- Evidence of right heart failure
- Kussmaul sign: no fall or even elevation JVP with inspiration
- Abnormal echo

- Dyspnea
- Fatigue
- JVD
- Hepatomegaly and ascites
- Edema
- Neck veins distend with inspiration (Kussmaul's sign)
- Pericardial knock (early diastolic sound)
  - Afib in 20%

### Causes:

- Cardiac surgery
- Viral infection
- Acute pericarditis
  - Mediastinal irradiation
- Rheumatoid arthritis, CTD

#### Management

Diurese with caution

Rate-control with caution

2-3 month trial of conservative measures prior to pericardiectomy

Pericardiectomy indicated in: NYHA Class II or III with persistent symptoms

In NYHA Class IV and those with cachexia, cirrhosis, markedly reduced cardiac output, benefit of surgery is negligible

 Table 10
 Constrictive pericarditis vs. restrictive cardiomyopathy: a brief overview of features for the differential diagnosis (Modified from Imazio et al.<sup>51</sup>)

Diagnostic evaluation	Constrictive pericarditis	Restrictive cardiomyopathy
Physical findings	Kussmaul sign, pericardial knock	Regurgitant murmur, Kussmaul sign may be present, S3 (advanced).
ECG	Low voltages, non-specific ST/T changes, atrial fibrillation.	Low voltages, pseudoinfarction, possible widening of QRS, left-axis deviation, atrial fibrillation.
Chest X-ray	Pericardial calcifications (1/3 of cases).	No pericardial calcifications.
Echocardiography	<ul> <li>Septal bounce.</li> <li>Pericardial thickening and calcifications.</li> <li>Respiratory variation of the mitral peak E velocity of &gt;25% and variation in the pulmonary venous peak D flow velocity of &gt;20%</li> <li>Colour M-mode flow propagation velocity (Vp) &gt;45 cm/sec.</li> <li>Tissue Doppler: peak e' &gt;8.0 cm/s.</li> </ul>	<ul> <li>Small left ventricle with large atria, possible increased wall thickness.</li> <li>E/A ratio &gt;2, short DT.</li> <li>Significant respiratory variations of mitral inflow are absent</li> <li>Colour M-mode flow propagation velocity (Vp) &lt;45 cm/sec</li> <li>Tissue Doppler:peak e' &lt;8.0 cm/s.</li> </ul>
Cardiac Catheterization	'Dip and plateau' or 'square root' sign, right ventricular diastolic, and left ventricular diastolic pressures usually equal, ventricular interdependence (i.e. assessed by the systolic area index >1.1).'	Marked right ventricular systolic hypertension (>50 mmHg) and left ventricular diastolic pressure exceeds right ventricular diastolic pressure (LVEDP >RVEDP) at rest or during exercise by 5 mmHg or more (RVEDP <1/3 RVSP).
CT/CMR	Pericardial thickness >3-4 mm, pericardial calcifications (CT), ventricular interdependence (real-time cine CMR).	Normal pericardial thickness (<3.0 mm), myocardial involvement by morphology and functional study (CMR).

# Case 1

 A 46-year-old-male patient with a pmhs of hypertension and smoking presented to the ED with chest pain.

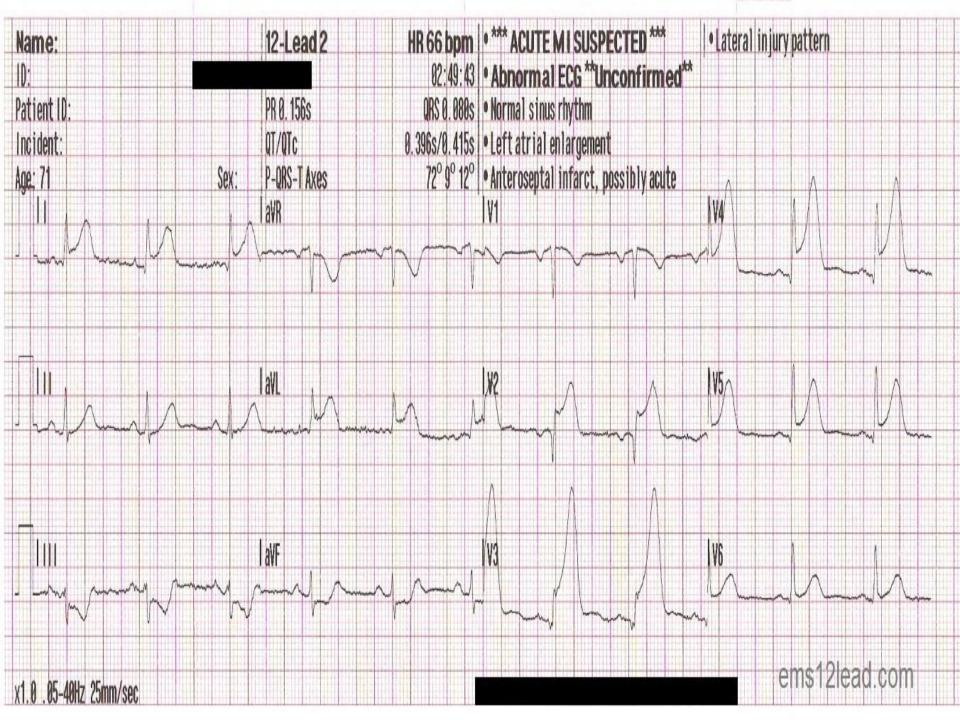

# Case 2

 A 25-year old male pt. presented with worsening dyspnea to the ED. His heart rate was 140 bpm and BP 80/40 mm Hg.

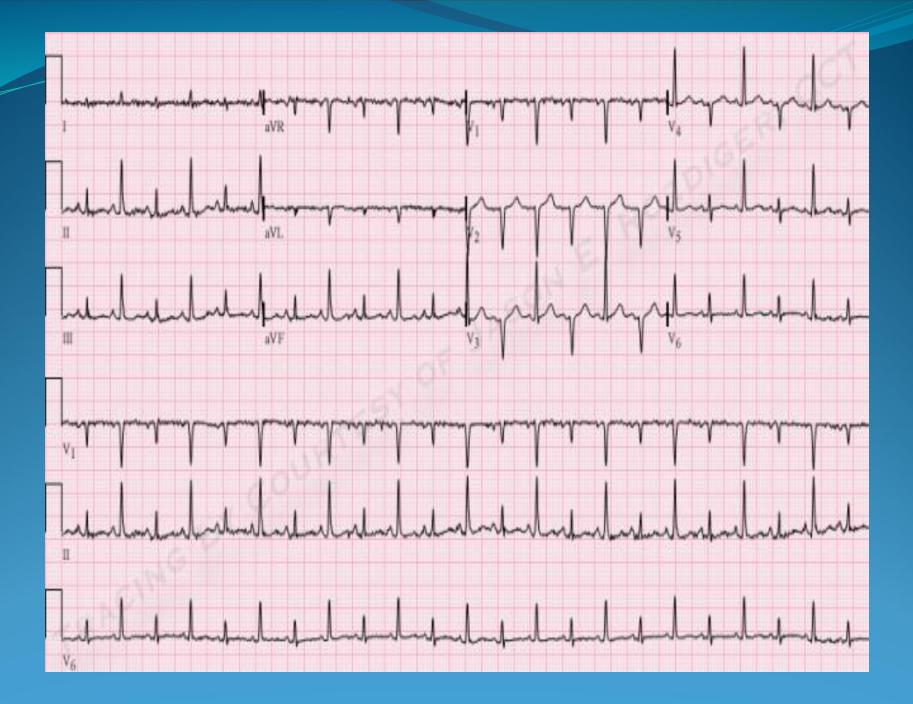

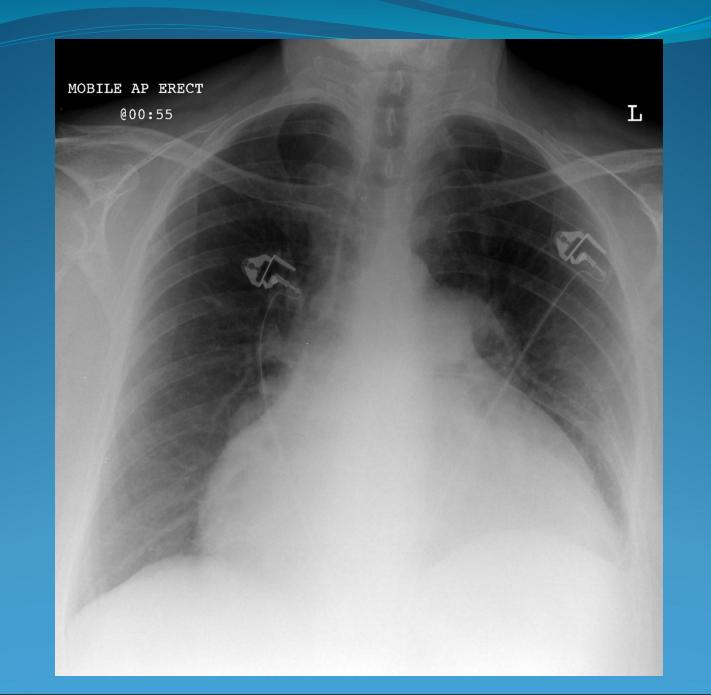

Thank you