Interstitial Lung Disease

Asma Albtoosh ,MD Respiratory and sleep medicine JUH

Definition

Group of pulmonary disorders characterized clinically by respiratory symptoms associated with :

- Radiologically diffused infiltrates.
- Histologically by distortion of the gas exchanging units.
- Physiologically by restriction of lung volumes and impaired oxygenation.

Pathophysiology

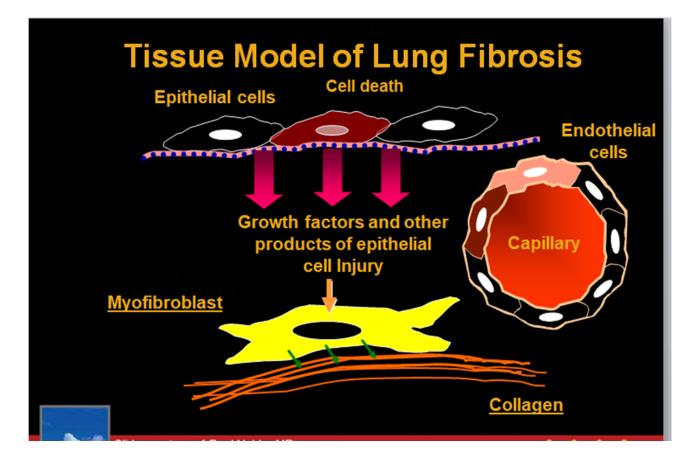

Pathophysiology

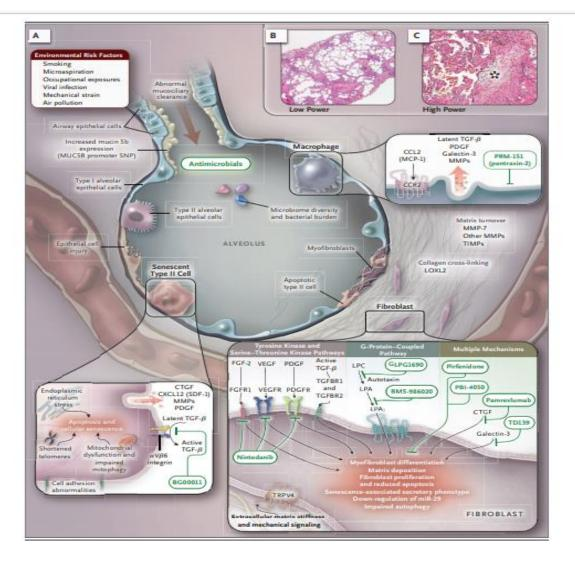

Evolution of ILDS 1970, TISSUES showed patterns and patterns given names

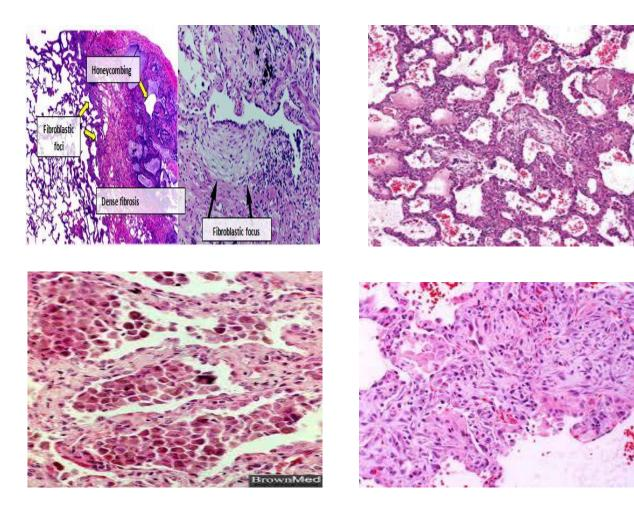

Classification ATS/ERS

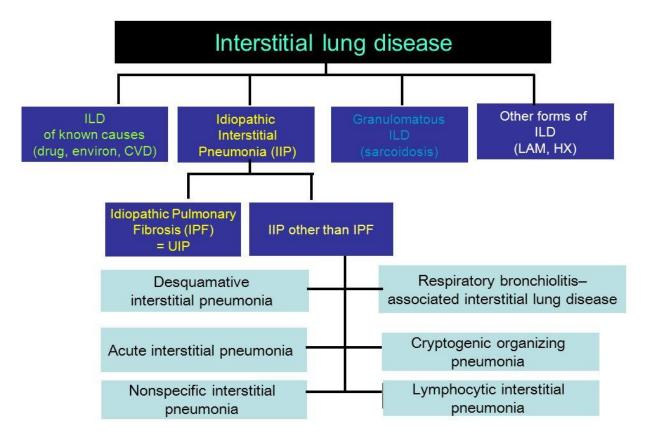

HRCT chest Gold standard imaging modality for assessment of ILD

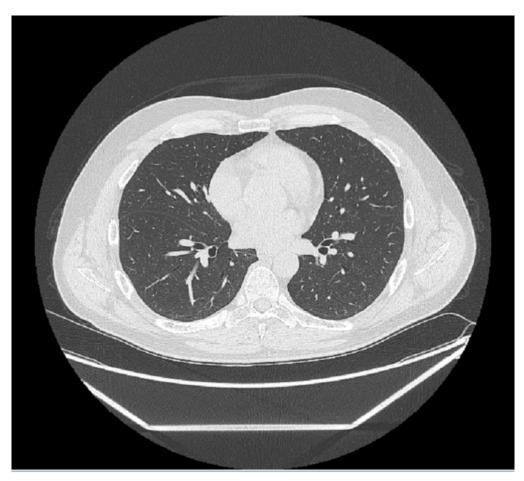

Secondary pulmonary lobule

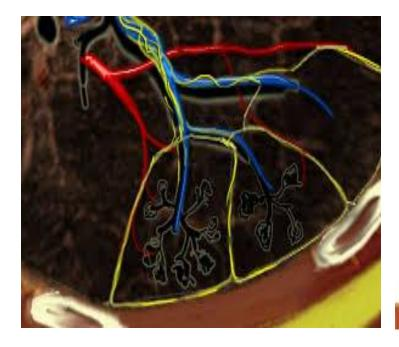

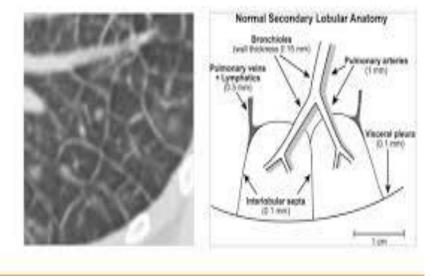

PATTERNS ON CHEST X-RAY

LINEAR

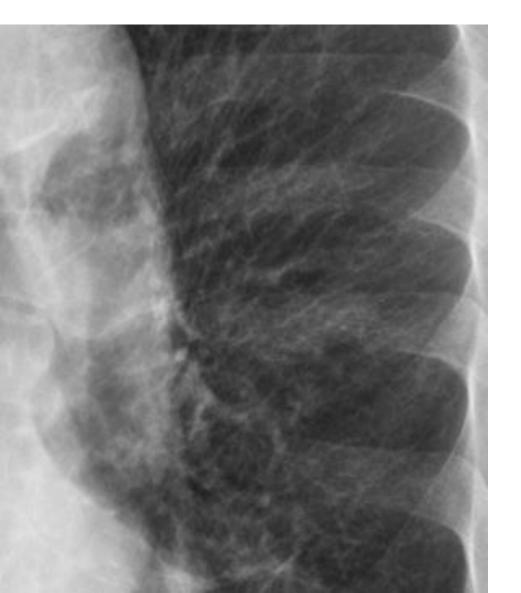

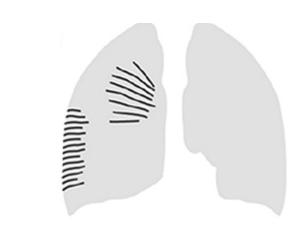

Linear

RETICULAR

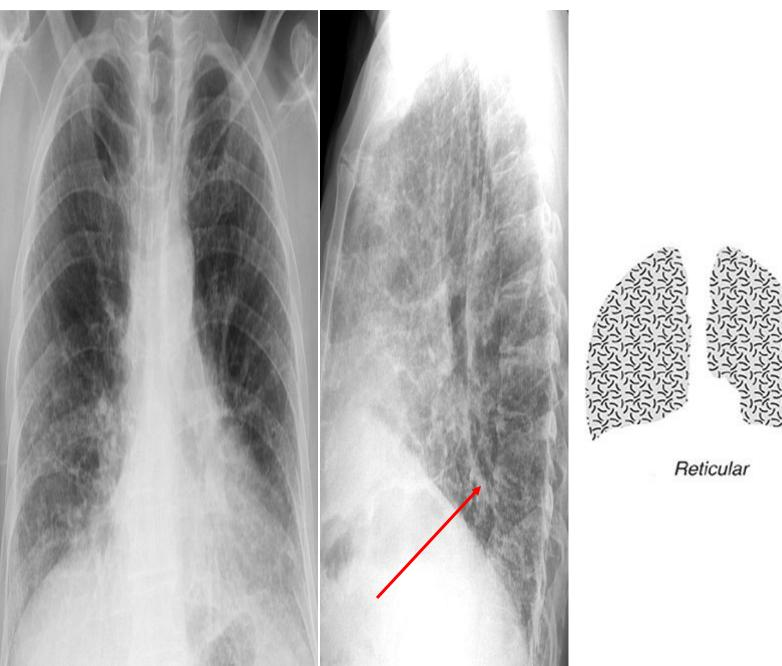

NODULAR

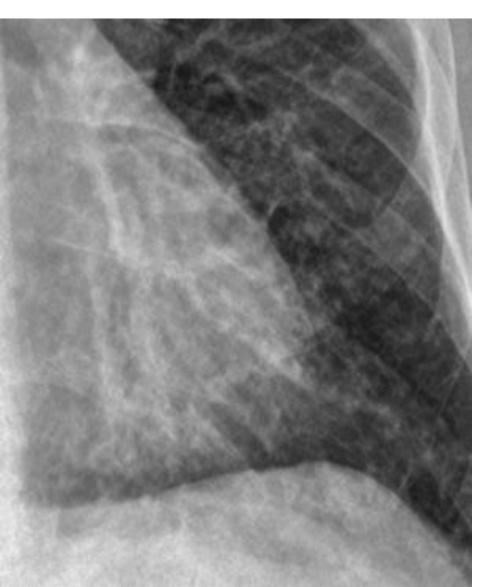

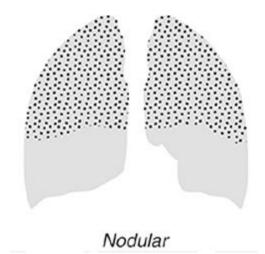

RETICULONODULAR

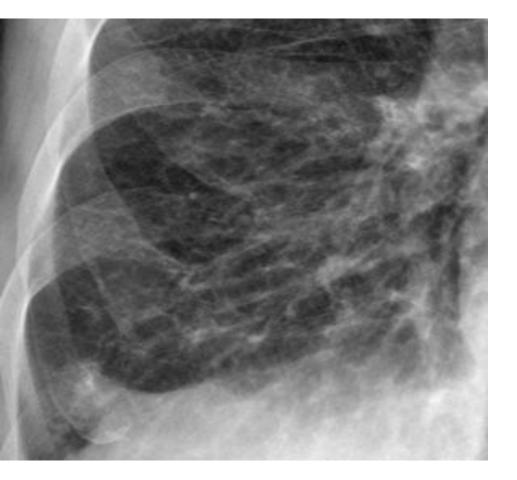

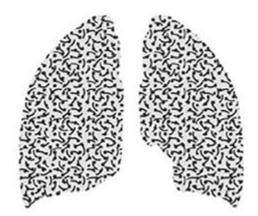

Reticulonodular

Interlobular septal thickening

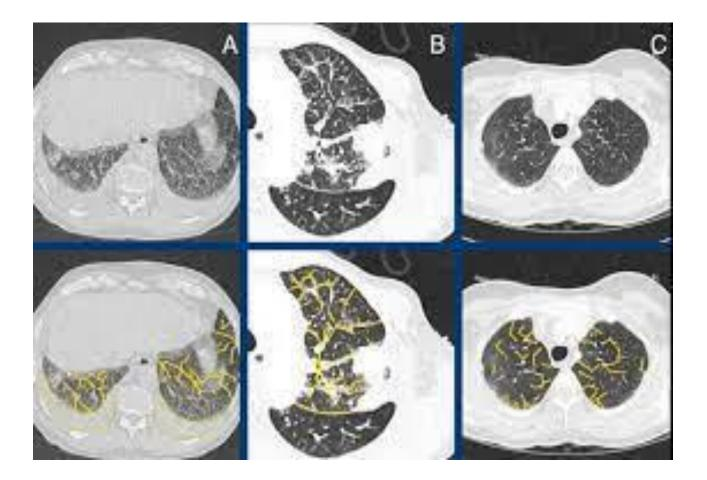

HRCT OF IPF

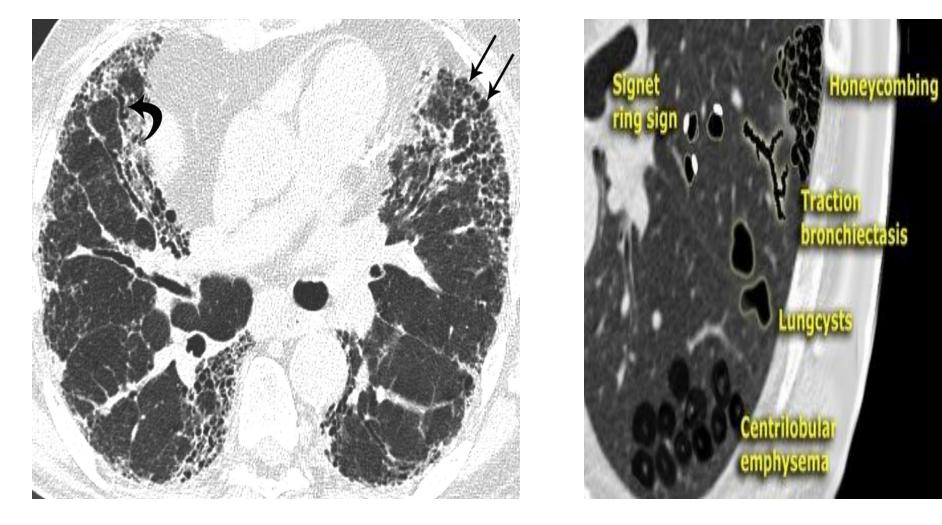

Honeycombing IPF

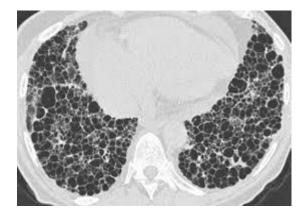

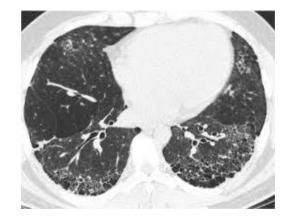



UIP	Probable UIP	Indeterminate for UIP	Alternative diagnosis
 Subpleural and basal predominant; distribution is often heterogeneous* Honeycombing with or without peripheral traction bronchiectasis or bronchiolectasis¹ 	 Subpleural and basal predominant; distribution is often heterogeneous Reticular pattern with peripheral traction bronchiolectasis or bronchiolectasis May have mild GGO 	 Subpleural and basal predominant Subtle reticulation; may have mild GGO or distortion ("early UIP pattern") CT features and/or distribution of lung fibrosis that do not suggest any specific etiology ("truly indeterminate for UIP") 	 Findings suggestive of another diagnosis, including: CT features: Cysts Marked mosaic attenuation

High resolution computed tomography patterns and UIP diagnosis

UIP: usual interstitial pneumonia; GGO: ground-glass opacities; CT: computed tomography; CTD: connective tissue disease; RA: rheumatoid arthritis.

* Variants of distribution: occasionally diffuse, may be asymmetrical.

¶ Superimposed CT features: mild GGO, reticular pattern, pulmonary ossification.

Reprinted with permission of the American Thoracic Society. Copyright © 2019 American Thoracic Society. Raghu G, Remy-Jardin M, Myers JL, et al. Diagnosis of Idiopathic Pulmonary Fibrosis. An Official ATS/ERS/JRS/ALAT Clinical Practice Guideline. Am J Respir Crit Care Med 2018; 198:e44-e68. The American Journal of Respiratory and Critical Care Medicine is an official journal of the American Thoracic Society.

IPF(Idiopathic pulmonary fibrosis) Histologically : UIP(usual interstitial pneumonia) Most common form of ILD .



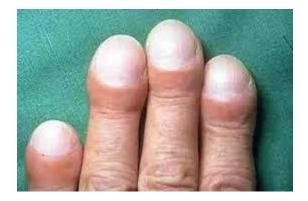



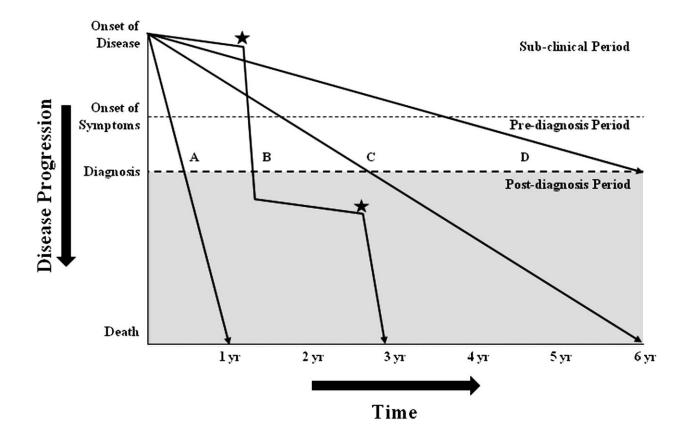

Published in: Brett Ley; Harold R. Collard; Talmadge E. King Jr.; *Am J Respir Crit Care Med* 2011 183431-440.

ATS/ERS definition of IPF

- A type of chronic fibrosing interstitial pneumonia.
- Unknown etiology limited to the lungs.
- Associated with a histologic pattern of usual interstitial pneumonia (UIP).
- ATS/ERS. Am J Respir Crit Care Med. 2002;165:277-304.

How can ILD be investigated?

- High resolution CT chest
 - Some causes have specific appearances
- Pulmonary function tests
- Lung Biopsy
- Blood tests
- MDT

... the choice of tests depends on the clinical presentation

Multidisciplinary meeting

Idiopathic Interstitial Pneumonia

What Is the Effect of a Multidisciplinary Approach to Diagnosis?

Kevin R. Flaherty, Talmadge E. King, Jr., Ganesh Raghu, Joseph P. Lynch III, Thomas V. Colby,



Nonpharmacologic Management

- Smoking cessation .
- Influenza, pneumococcal, and other age-appropriate vaccines should be administered.
- Supplemental Oxygen.
- Pulmonary Rehabilitation .
- Lung Transplantation .
- Lung Cancer identification.

Pharmacologic Management

Pirfenidone . Nintedanib .

The NEW ENGLAND JOURNAL of MEDICINE

ESTABLISHED IN 1812

MAY 29, 2014

VOL. 370 NO. 22

Efficacy and Safety of Nintedanib in Idiopathic Pulmonary Fibrosis

Luca Richeldi, M.D., Ph.D., Roland M. du Bois, M.D., Ganesh Raghu, M.D., Arata Azuma, M.D., Ph.D., Kevin K. Brown, M.D., Ulrich Costabel, M.D., Vincent Cottin, M.D., Ph.D., Kevin R. Flaherty, M.D., David M. Hansell, M.D., Yoshikazu Inoue, M.D., Ph.D., Dong Soon Kim, M.D., Martin Kolb, M.D., Ph.D., Andrew G. Nicholson, D.M., Paul W. Noble, M.D., Moisés Selman, M.D., Hiroyuki Taniguchi, M.D., Ph.D., Michèle Brun, M.Sc., Florence Le Maulf, M.Sc., Mannaïg Girard, M.Sc., Susanne Stowasser, M.D., Rozsa Schlenker-Herceg, M.D., Bernd Disse, M.D., Ph.D., and Harold R. Collard, M.D., for the INPULSIS Trial Investigators*







Pirfenidone for idiopathic pulmonary fibrosis: analysis of pooled data from three multinational phase 3 trials

Paul W. Noble¹, Carlo Albera², Williamson Z. Bradford³, Ulrich Costabel⁴, Roland M. du Bois⁵, Elizabeth A. Fagan³, Robert S. Fishman³, Ian Glaspole⁶, Marilyn K. Glassberg⁷, Lisa Lancaster⁸, David J. Lederer⁹, Jonathan A. Leff³, Steven D. Nathan¹⁰, Carlos A. Pereira¹¹, Jeffrey J. Swigris¹², Dominique Valeyre¹³ and Talmadge E. King Jr¹⁴

The NEW ENGLAND JOURNAL of MEDICINE

ORIGINAL ARTICLE

Nintedanib for Systemic Sclerosis– Associated Interstitial Lung Disease

Oliver Distler, M.D., Kristin B. Highland, M.D., Martina Gahlemann, M.D., Arata Azuma, M.D., Aryeh Fischer, M.D., Maureen D. Mayes, M.D., Ganesh Raghu, M.D., Wiebke Sauter, Ph.D., Mannaig Girard, M.Sc., Margarida Alves, M.D., Emmanuelle Clerisme-Beaty, M.D., Susanne Stowasser, M.D., Kay Tetzlaff, M.D., Masataka Kuwana, M.D., and Toby M. Maher, M.D., for the SENSCIS Trial Investigators*

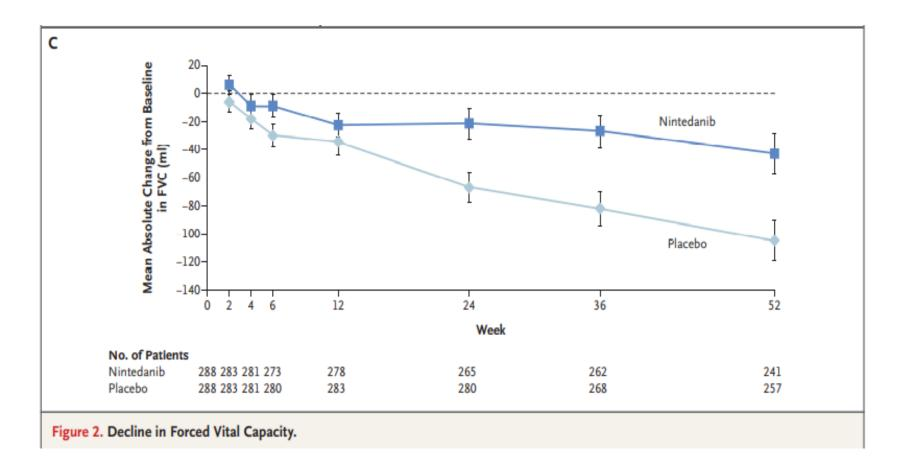

Oliver distler, et al, Safety and Efficacy of Nintedanib in ILD associated with systemic sclerosis. N Engl J Med 2019;380:2518-28

The NEW ENGLAND JOURNAL of MEDICINE

ORIGINAL ARTICLE

Nintedanib in Progressive Fibrosing Interstitial Lung Diseases

K.R. Flaherty, A.U. Wells, V. Cottin, A. Devaraj, S.L.F. Walsh, Y. Inoue, L. Richeldi, M. Kolb, K. Tetzlaff, S. Stowasser, C. Coeck, E. Clerisme-Beaty, B. Rosenstock, M. Quaresma, T. Haeufel, R.-G. Goeldner, R. Schlenker-Herceg, and K.K. Brown, for the INBUILD Trial Investigators*

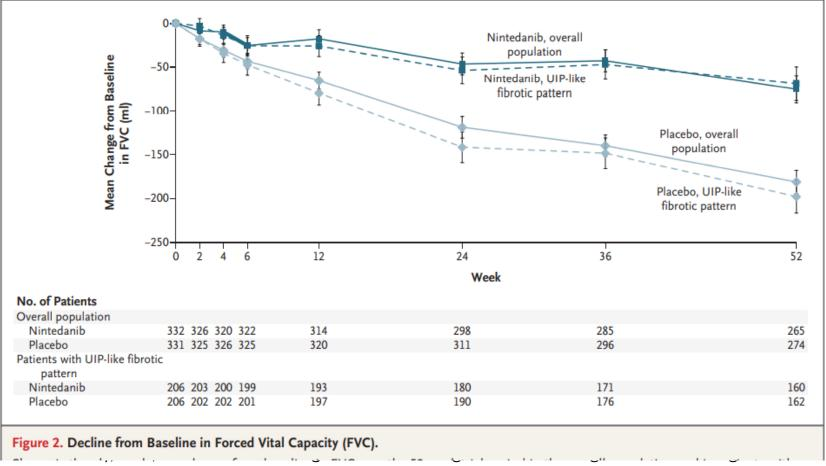

2019;381:1718-27

ORIGINAL ARTICLE

Prednisone, Azathioprine, and N-Acetylcysteine for Pulmonary Fibrosis

The Idiopathic Pulmonary Fibrosis Clinical Research Network*

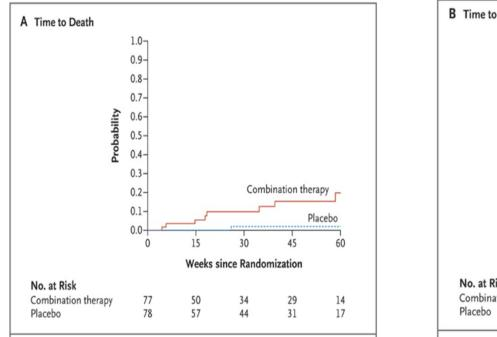

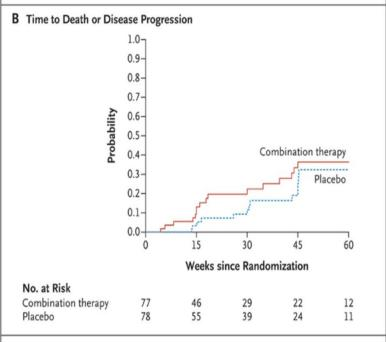

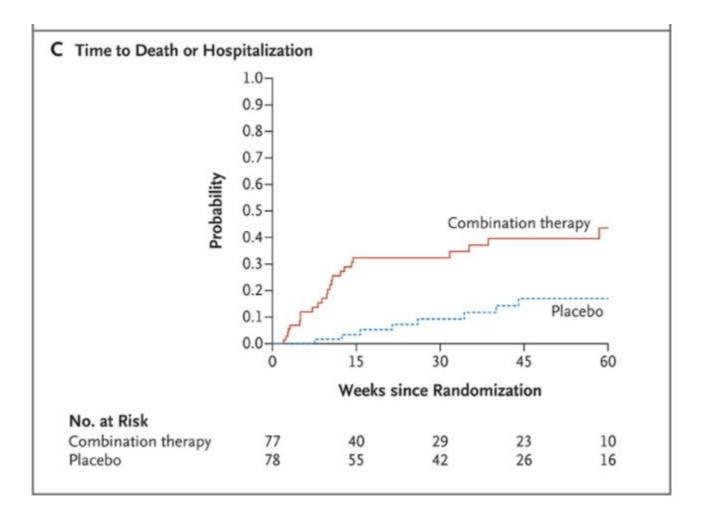

Prednisone, azathioprine, and N-acetylcysteine for pulmonary fibrosis.Raghu G, Anstrom KJ, King TE Jr, Lasky JA, Martinez FJ SON Engl J Med. 2012;366(21):1968.

Other ILDS



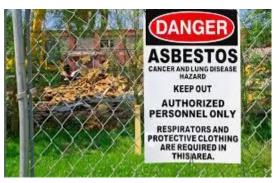

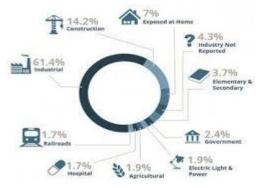







Hypersensitivity pneumonitis (HP)





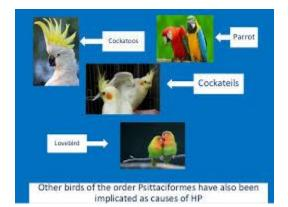

Velcro crackles Fine end inspiratory



Connective tissue related ILD 1. Systemic lupus erythematosus 2 ,4,5 Scleroderma 3.Rheumatoid arthritis .

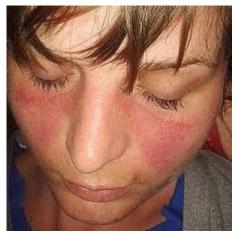

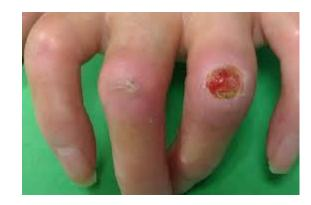

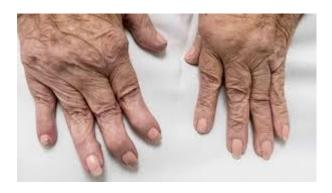



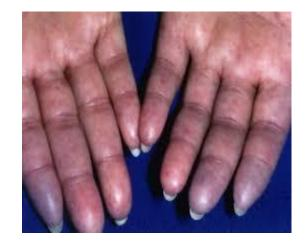

Sarcoidosis

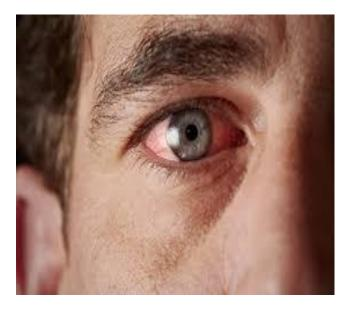

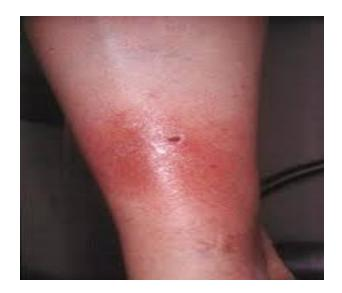

Dermatomyositis/Polymyositis

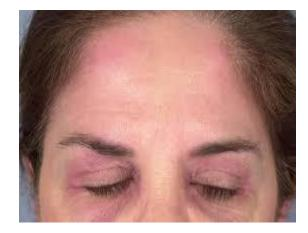

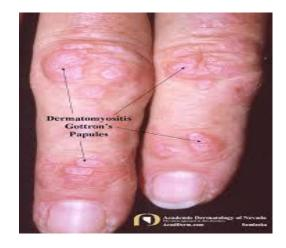

Sarcoidosis

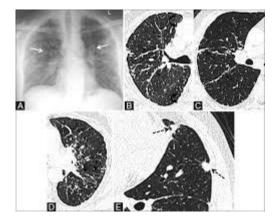

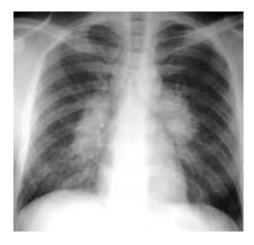

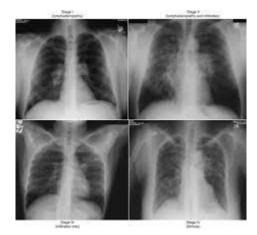

Asbestosis

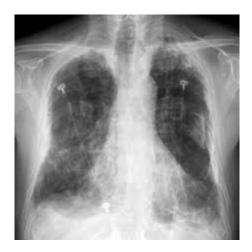

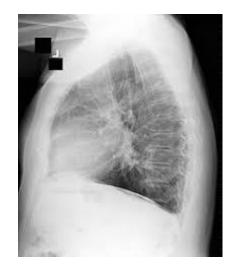

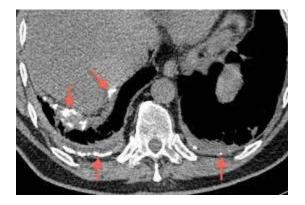

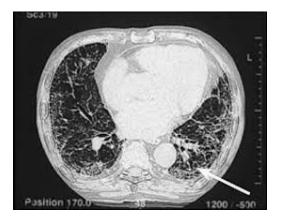

Honeycombing IPF

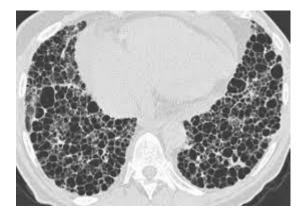





Smoking related interstitial lung disease

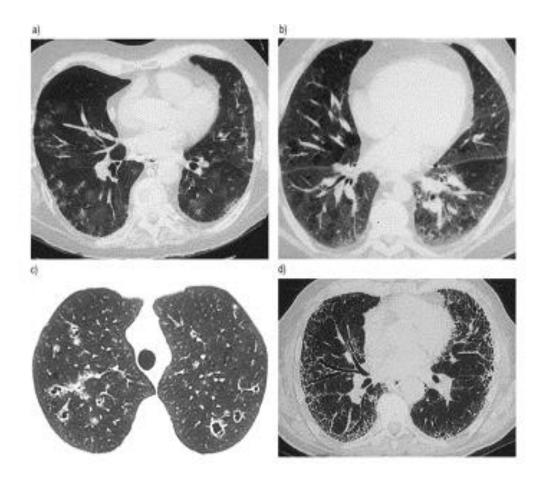

Drug induced Radiation induced

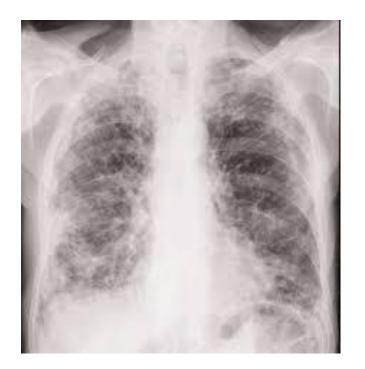

Thank you