GUS 2023 PATHOLOGY LAB - I

Dr. Nisreen Abu Shahin Associate professor of Pathology Faculty of Medicine

HYDRONEPHROSIS

Causes ? Congenital and acquired Consequences? Chronic renal failure if not treated early

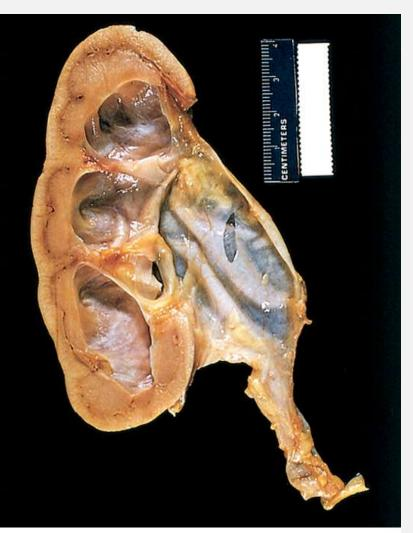

© Elsevier. Kumar et al: Robbins Basic Pathology 8e - www.studentconsult.com

SIMPLE RENAL CYSTS

what is the clinical significance?

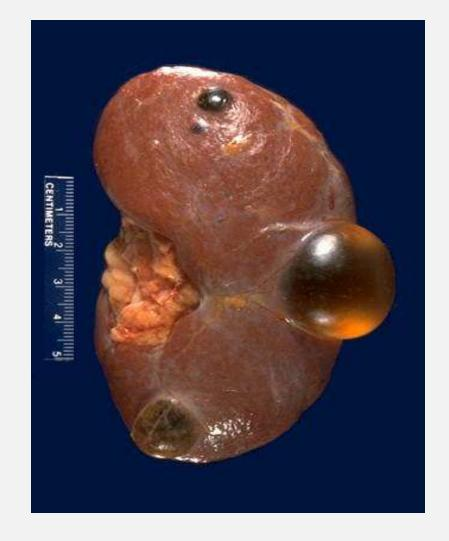

PKD ADULT TYPE

•what is the clinical significance?

• name genetic abnormalities.

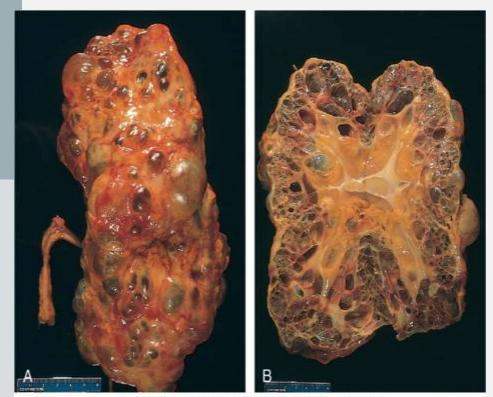

C Elsevier. Kumar et al: Robbins Basic Pathology 8e - www.studentconsult.com

NEPHRONOPHTHISIS-MEDULLARY CYSTIC DISEASE COMPLEX

- Location of cysts?
- what is the clinical significance?

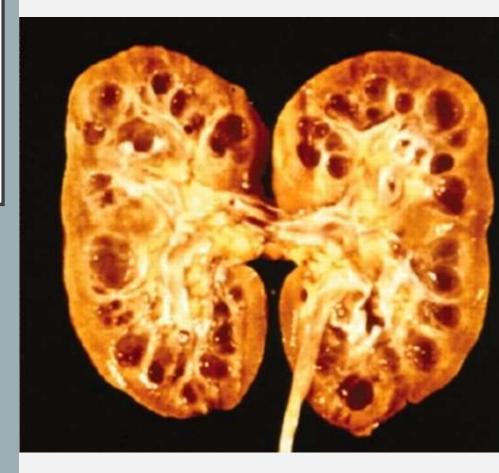

CLEAR RENAL CELL CARCINOMA

•Name a genetic predisposing factor?

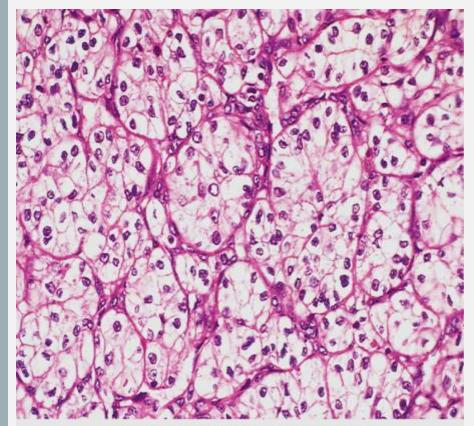

② Elsevier. Kumar et al: Robbins Basic Pathology 8e - www.studentconsult.com

RCC

Types?
morphology ?
paraneoplastic syndrome associated with this tumor?

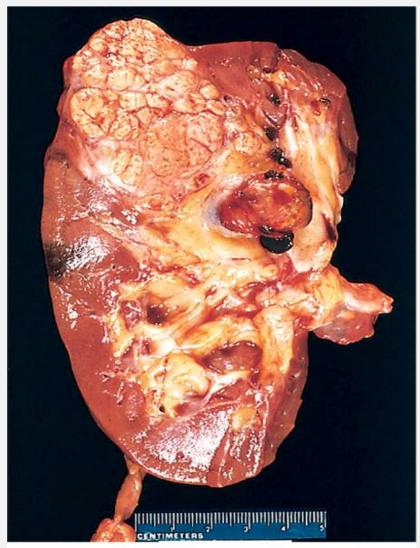

© Elsevier. Kumar et al: Robbins Basic Pathology 8e - www.studentconsult.com

UROTHELIAL PAPILLARY CARCINOMA- LOW GRADE

Risk factors?

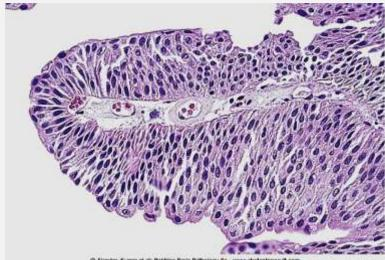

② Elievier: Kumar et al: Robbins Basic Pathology Be - www.studentconsult.com