Microbiology of the central nervous system



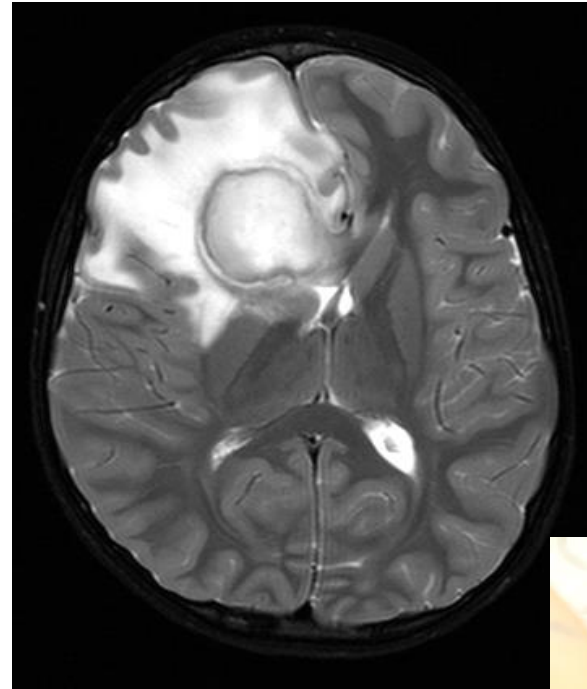

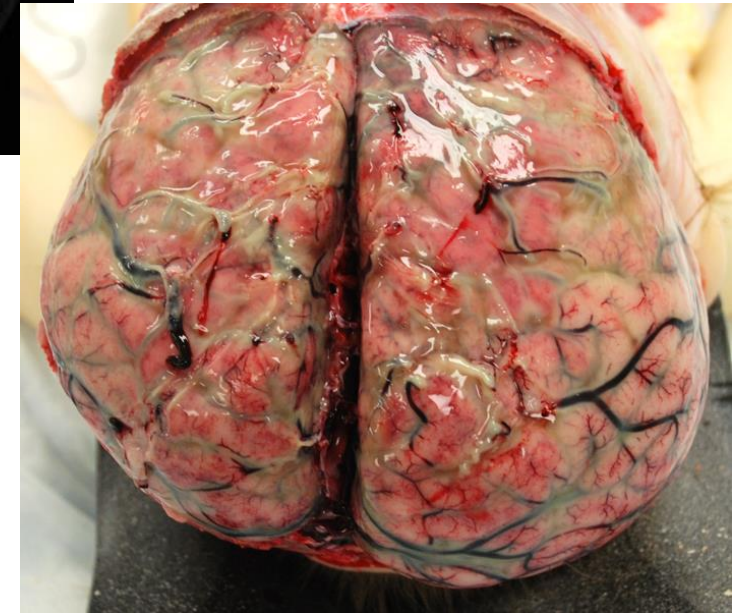

Anas Abu-Humaidan
M.D. Ph.D.

Overview

In this lecture we will discuss the following :

- Encephalitis
- Transmissible spongiform encephalopathies

What is encephalitis and how is it different from meningitis?

- **Encephalitis** is an inflammation of the brain parenchyma that arises from **penetration of the blood–brain barrier or overlying meninges**.
- In meningitis the inflammatory response is limited largely to the meninges.
- **Meningitis** is **more common** than encephalitis, and the meninges appear to play a protective role in **limiting pathogen spread** to the CNS.



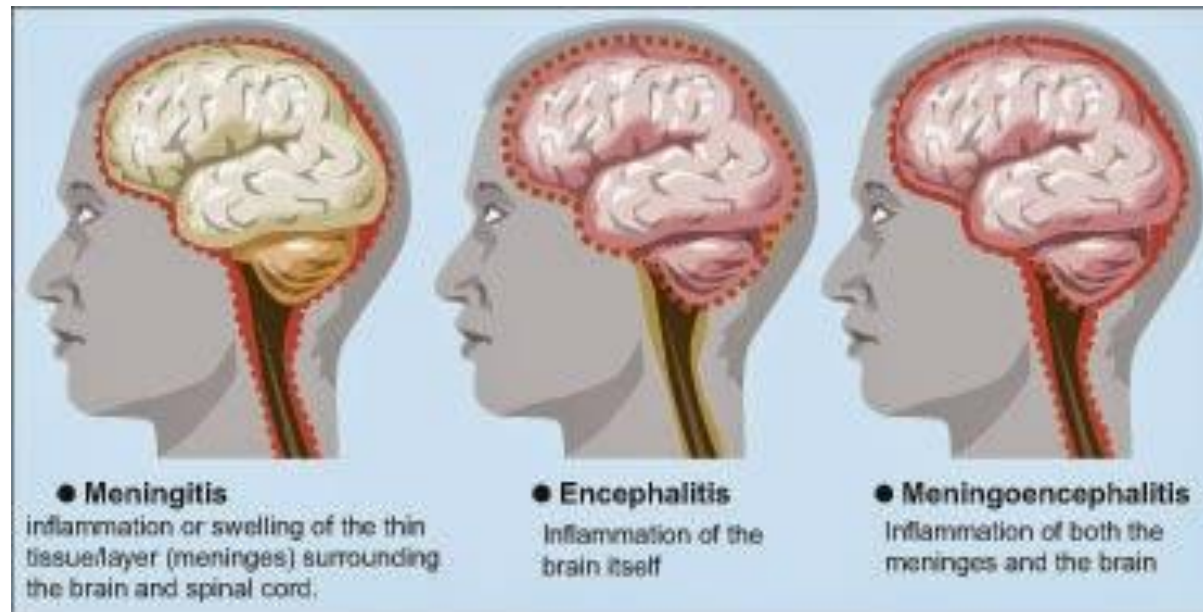

Viral spread to the CNS

- Invasion of **Sensory and motor Nerve Endings.**
- Infection of **Brain Microvascular Endothelium**
- Invasion by Infected **Circulating Leukocytes**



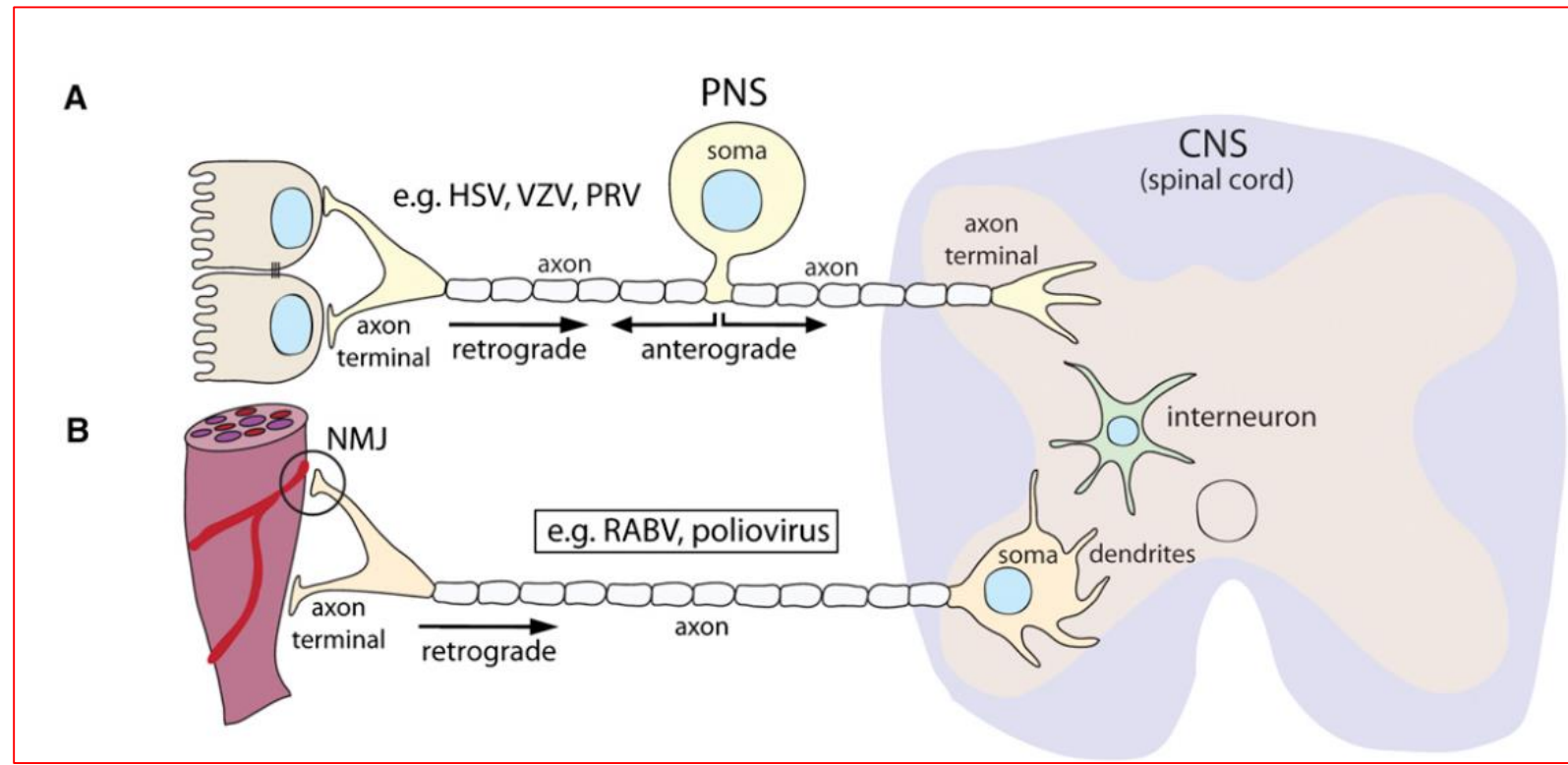

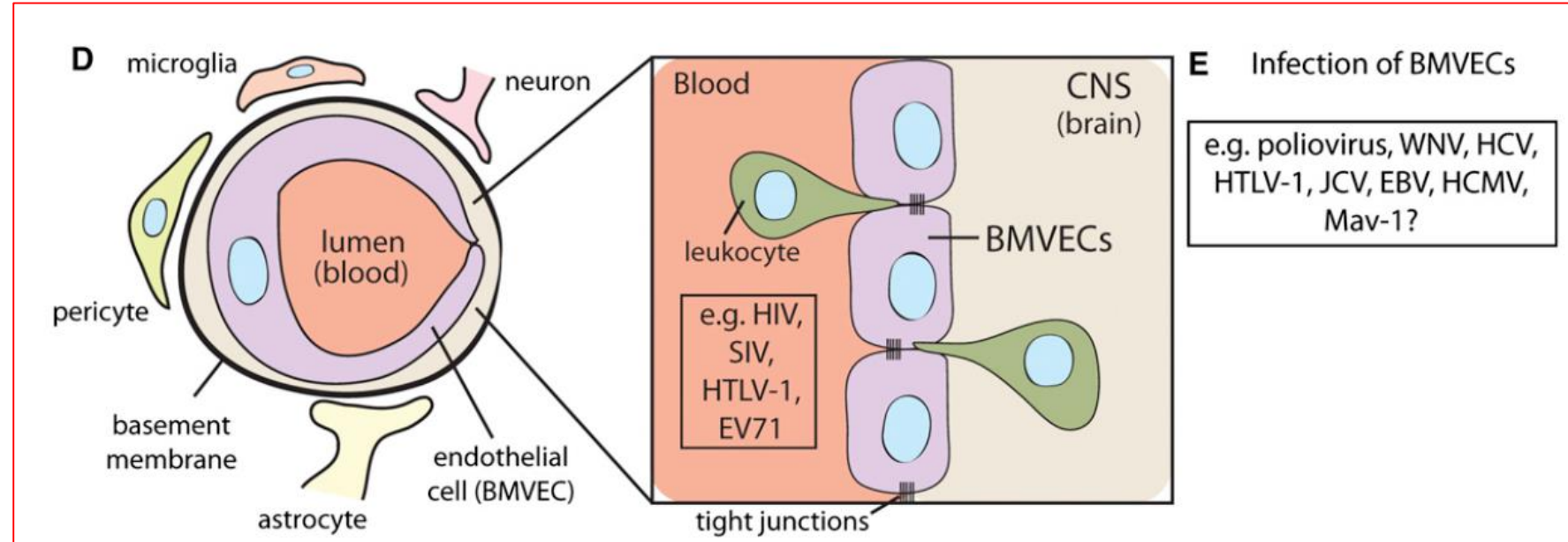

Synchronous Neutrophil Extravasation During VSV Encephalitis

Microglia Activated by a CNS Viral Infection



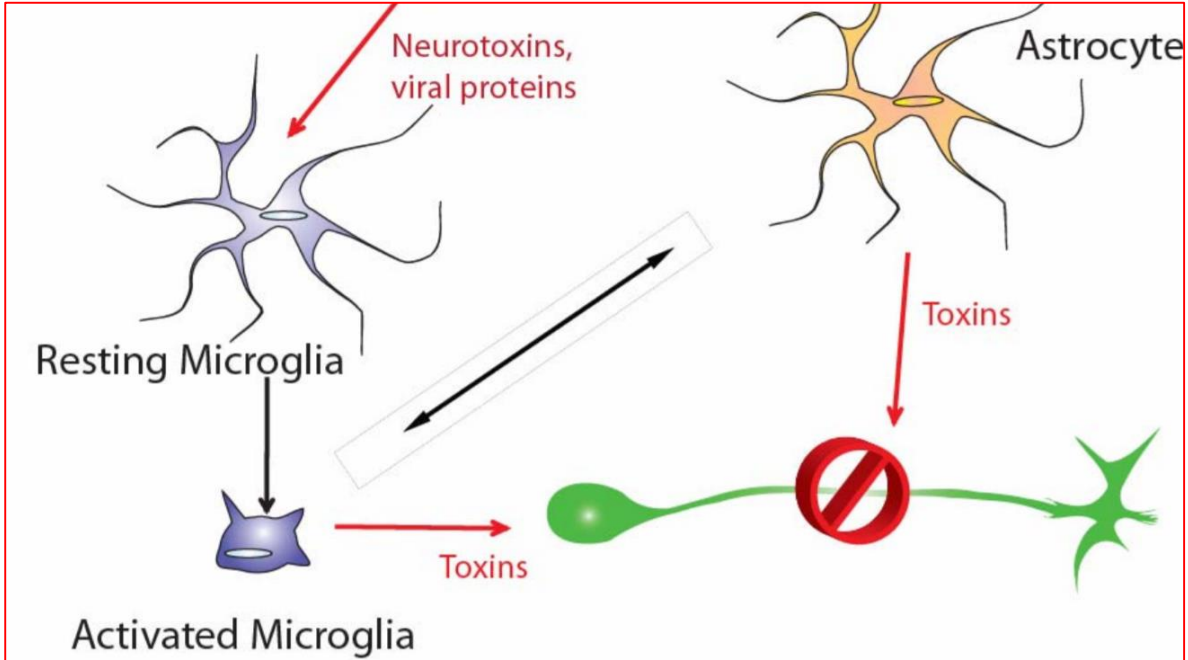

Virus Induced Immune-Mediated CNS Pathogenesis

- Microglia, the innate immune cells that reside in the CNS parenchyma, deploy innate immune mechanisms to control virus spread shortly after CNS infection.
- Microglia are nonredundant antigen-presenting cells in the CNS that regulate adaptive immune responses after infection.
- Microglia are involved in CNS damage following the acute phase of viral encephalitis, which does not stop after virus elimination from the CNS.



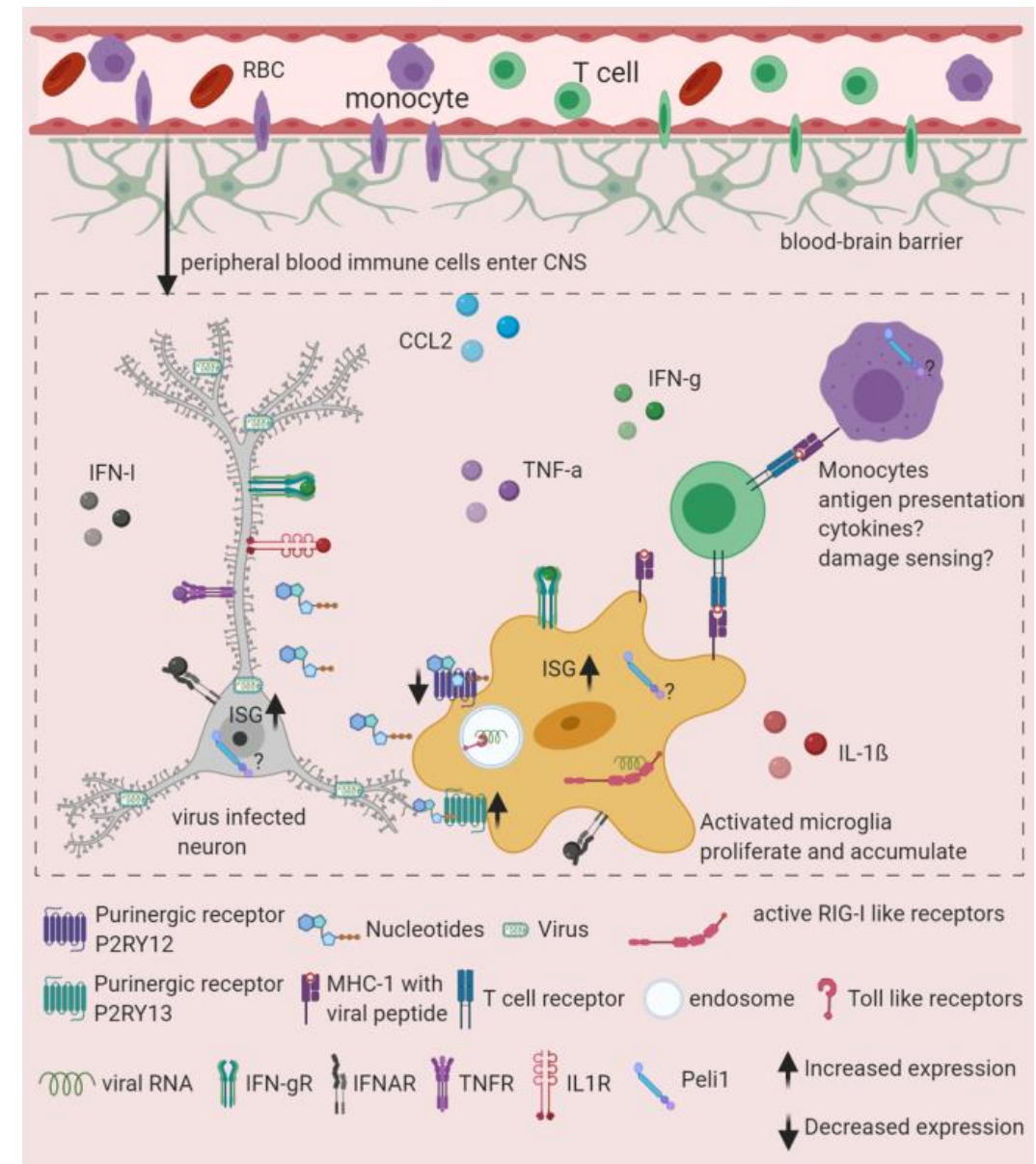

The roles of microglia in viral encephalitis: from senseome to therapeutic targeting <https://www.nature.com/articles/s41423-020-00620-5#Sec9>

How do encephalitis patients present?

In addition to **fever** and **headache**, and symptoms of accompanying meningitis (if present), The patient with encephalitis commonly has;

- An altered level of consciousness (**hallucinations, agitation, personality change, behavioural abnormalities**), or a
- Depressed level of consciousness ranging from mild **lethargy** to **coma**,
- An evidence of either **focal** or **diffuse neurologic signs** and symptoms (aphasia, ataxia, upper or lower motor neuron patterns o weakness).
- Focal or generalized **seizures** occur in many patients with encephalitis.

Neurotropic viruses typically cause pathologic injury in distinct regions of the CNS. But cannot be distinguished only by clinical examination.

What are the commonly encountered pathogens?

Despite comprehensive diagnostic efforts, the majority of cases of acute encephalitis of suspected viral etiology **remain of unknown cause.**

Many viruses can cause encephalitis, but the **most commonly** identified viruses causing sporadic cases of acute encephalitis in immunocompetent adults are **herpesviruses** (HSV, VZV, EBV).

Epidemics of encephalitis are caused by **arboviruses** (viruses that are transmitted by arthropod vectors). Since 2002 West Nile virus (**WNV**) has been the cause of majority of outbreaks.

West Nile Virus Transmission Cycle



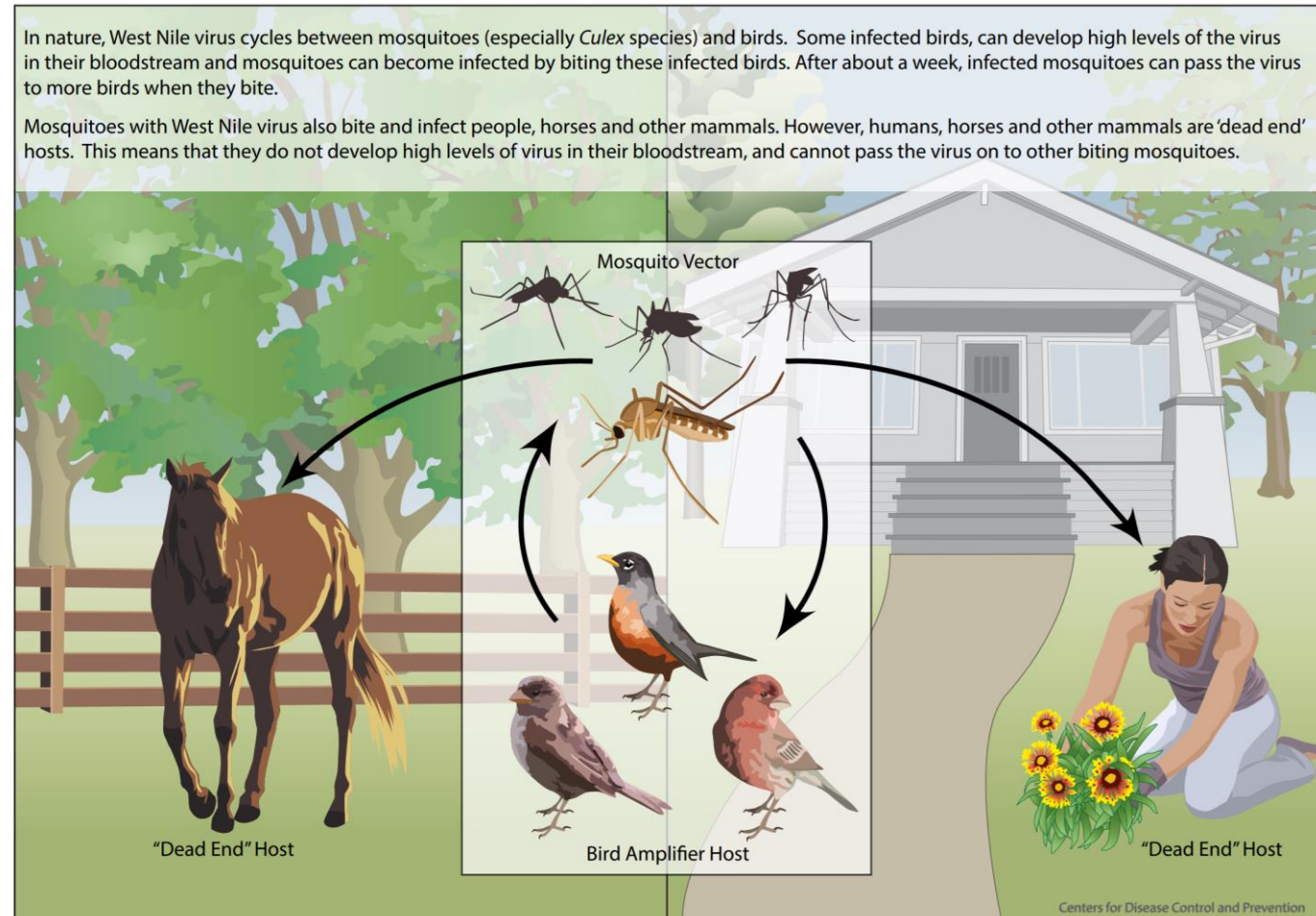

Rabies virus as a cause of encephalitis

Rabies is a **zoonotic infection** that occurs in a variety of Mammals, transmitted to humans through **bites**.

- Incubation period ranges from days to less than a year.
- In addition to encephalitis symptoms, in encephalitic (furious) rabies, episodes of hyperexcitability are typically followed by periods of complete lucidity that become shorter as the disease progresses
- Brainstem dysfunction progresses rapidly, and coma— followed within days by death—is the rule unless the course is prolonged by supportive measures.



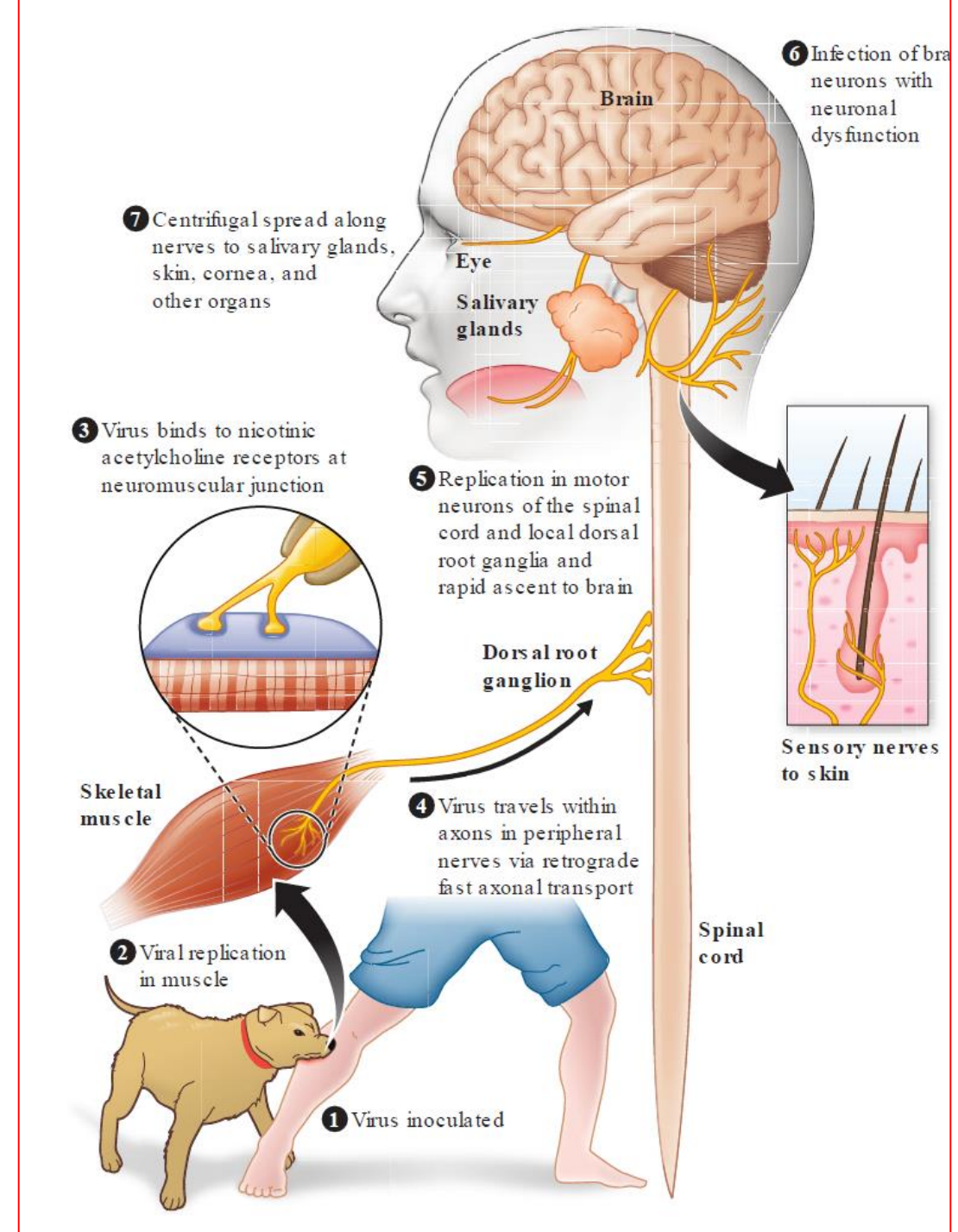

- On the basis of exposure and local epidemiologic information, the physician must decide whether initiation of **post exposure prophylaxis** is warranted
- Prophylaxis involves **wound care**, and passive immunization with rabies immune globulin.

TABLE 105-1

CLINICAL STAGES OF RABIES		
PHASE	TYPICAL DURATION	SYMPTOMS AND SIGNS
Incubation period	20–90 days	None
Prodrome	2–10 days	Fever, malaise, anorexia, nausea, vomiting; paresthesias, pain, or pruritus at the wound site
Acute neurologic disease		
Encephalitic (80%)	2–7 days	Anxiety, agitation, hyperactivity, bizarre behavior, hallucinations, autonomic dysfunction, hydrophobia
Paralytic (20%)	2–10 days	Flaccid paralysis in limb(s) progressing to quadriplegia with facial paralysis
Coma, death ^a	0–14 days	

^aRecovery is rare.

Source: MAW Hattwick: Rabies virus, in *Principles and Practice of Infectious Diseases*, GL Mandell et al (eds). New York, Wiley, 1979, pp 1217–1228. Adapted with permission from Elsevier.

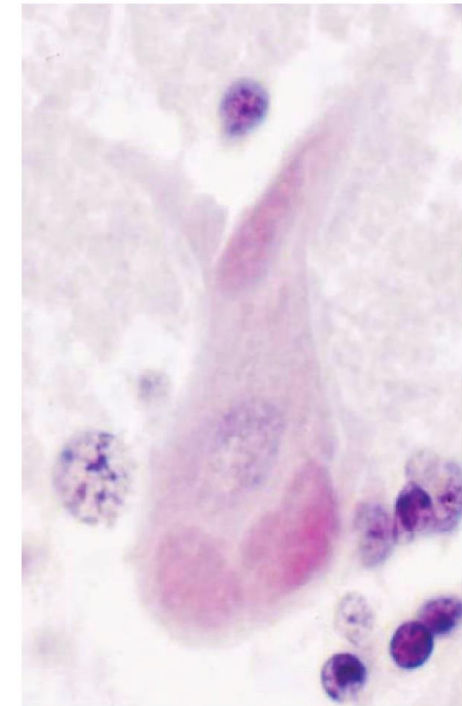

FIGURE 105-3

Three large Negri bodies in the cytoplasm of a cerebellar Purkinje cell from an 8-year-old boy who died of rabies after being bitten by a rabid dog in Mexico. (From AC Jackson, E Lopez-Corella: *N Engl J Med* 335:568, 1996. © Massachusetts Medical Society.)



Pause (k)

Rabies 3/3



The Lancet
50.2K subscribers

Subscribe

👍 3.9K



➦ Share

📄 Downloaded



How to diagnose a suspected encephalitis patient ?

- **Lumber puncture:** CSF profile is indistinguishable from that of viral meningitis and typically consists of a **lymphocytic pleocytosis**, a **mildly elevated protein** concentration, and a **normal glucose** concentration.
- **CSF PCR** has become the primary diagnostic test for viral CNS infections.
- **Serology:** Anti WNV IgM antibodies in the CSF are diagnostic for WNV encephalitis.
- **Neuroimaging:** can help identify or exclude alternative diagnoses and assist in the differentiation between focal, as opposed to a diffuse, encephalitic process.
- **Brain biopsy**

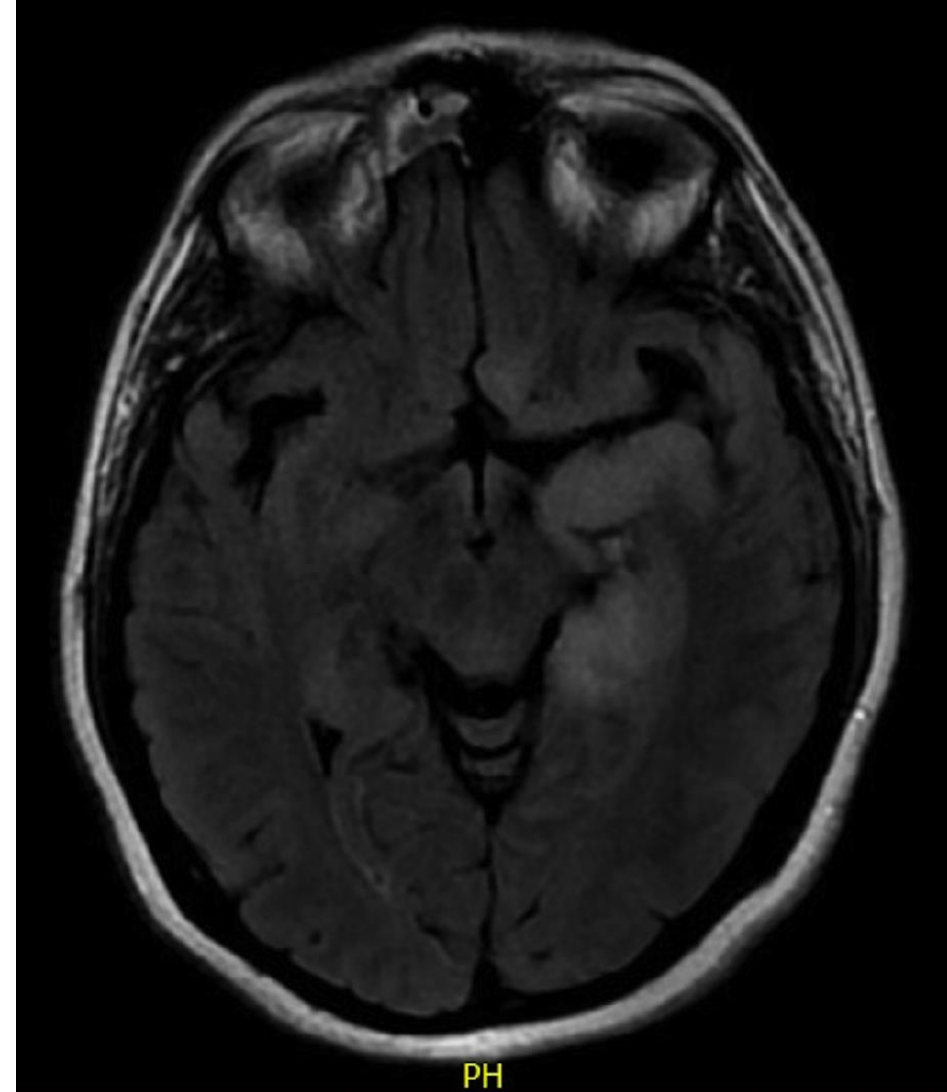

Figure 1 Herpes simplex virus (HSV) encephalitis. Brain magnetic resonance image of a patient who presented with memory impairment, headaches, and fevers. Axial T2 fluid-attenuated inversion recovery (FLAIR) imaging shows left hemispheric hyperintensity in the anterior and medial temporal lobe and mass effect approaching the midbrain. HSV DNA was detected in the cerebrospinal fluid by polymerase chain reaction.

Management and sequelae of encephalitis

- In the initial stages of encephalitis, many patients will require care in an **intensive care unit**. Basic management and supportive therapy should include **careful monitoring of vital signs and ICP**.
- **Acyclovir** is of benefit in the treatment of HSV (and VSV and EBV severe infections) and should be **started empirically** in patients with suspected viral encephalitis, while awaiting viral diagnostic studies.
- There is considerable variation in the incidence and severity of sequelae in patients surviving viral encephalitis. Many patients with WNV infection have **sequelae**, including **cognitive impairment; weakness; and hyper- or hypokinetic movement disorders**, including tremor, myoclonus, and parkinsonism.

Prions

Prions are abnormal, pathogenic agents that are transmissible and are able to induce **abnormal folding** of specific normal cellular proteins called **prion proteins (PrP)** that are found most abundantly in the brain.

Prions composed of the prion protein (PrP) are hypothesized as the cause of **transmissible spongiform encephalopathies (TSEs)**.



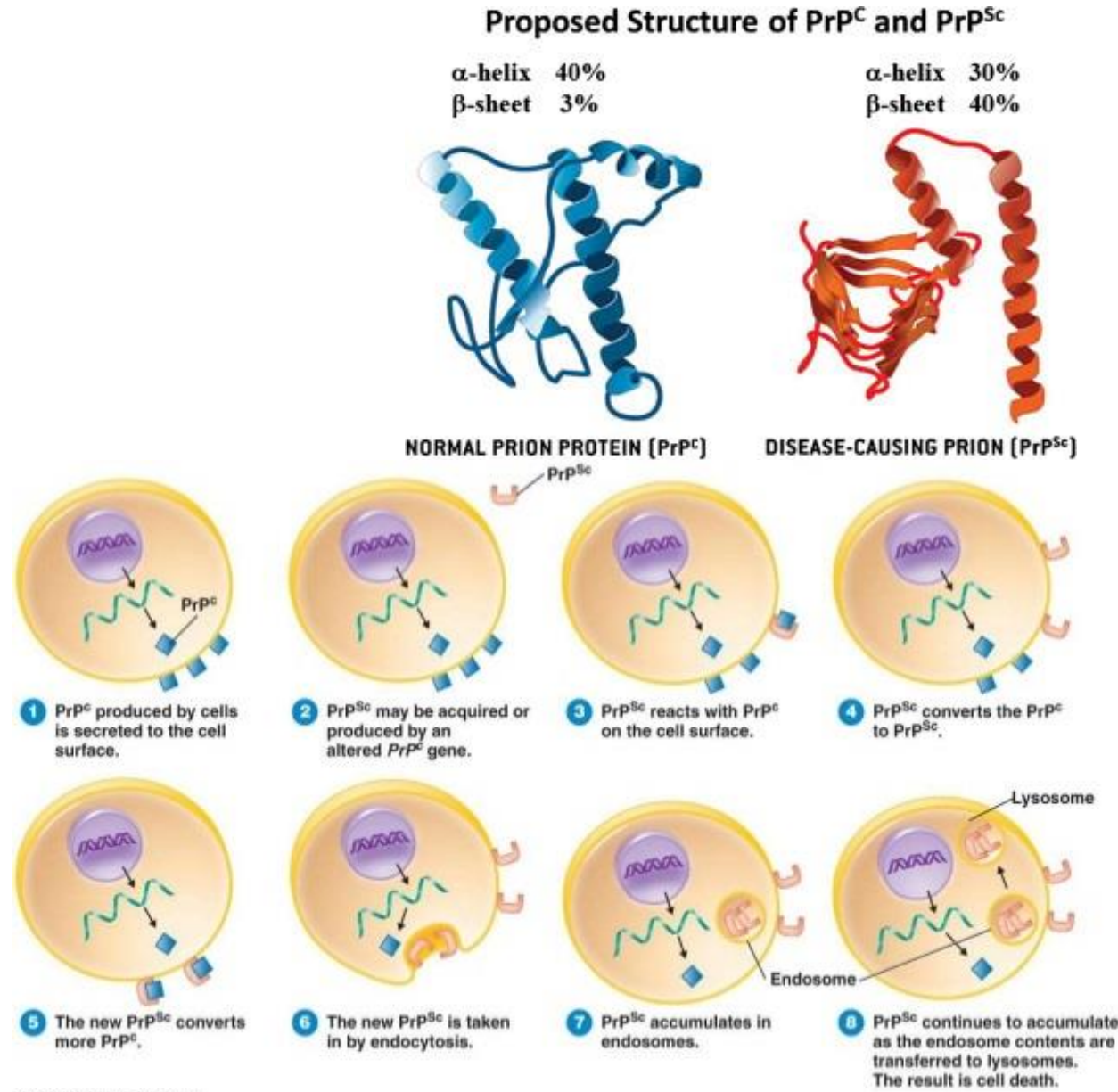

transmissible spongiform encephalopathies (TSEs).

- **Transmissible Spongiform Encephalopathies (TSEs)** are a group of diseases that affect the brain and nervous system of humans and animals. The diseases are characterised by a degeneration of cerebral cortex & cerebellum tissue giving it a sponge-like appearance.
- **TSEs in humans include:**
 - 1- **Creutzfeldt–Jakob disease (4 forms):**
 - the sporadic (sCJD) - the hereditary/familial (fCJD)
 - the iatrogenic (iCJD) - the variant form (vCJD).
 - 2- **Kuru.**
 - 3- **Fatal familial insomnia (FFI).**
- **TSEs in animals include:**
 - 1- **Scrapie** in **sheep and goats**.
 - 2- **Bovine spongiform encephalopathy (BSE) in cows.**
(Madcow disease)



Kuru



Scrapie

Forms of CJD

Sporadic (sCJD)

- The infectious prions are believed to be made by an **error of the cell machinery** that makes proteins and controls their quality.
- These errors are more likely to occur with **aging**, which explains the general advanced age at onset of CJD and other prion diseases.

Familial (fCJD)

- If the prion protein gene is altered in a person's **sperm or egg cells**, the mutation can be **transmitted** to the person's offspring.
- The particular mutation found in each family affects **how frequently the disease appears** and what **symptoms are most noticeable**.

acquired (iCJD)/(vCJD)

- **Iatrogenic:** Accidental transmission of CJD to humans appears to have occurred with **corneal transplantation, contaminated (EEG) electrode implantation, and surgical procedures**.
- **Variant:** Acquired by **eating meat** from cattle affected by **BSE, "mad cow" disease**.

Signs & Symptoms of CJD

- **Rapidly progressive dementia** (confusion, disorientation, and problems with memory, thinking, planning and judgment).
- **Rigidity.**
- Agitation, apathy and mood swings.
- **Myoclonus.**
- As the condition worsens physical manifestations such as:
 - Ataxia.**
 - speech impairment.**
 - changes in gait.**



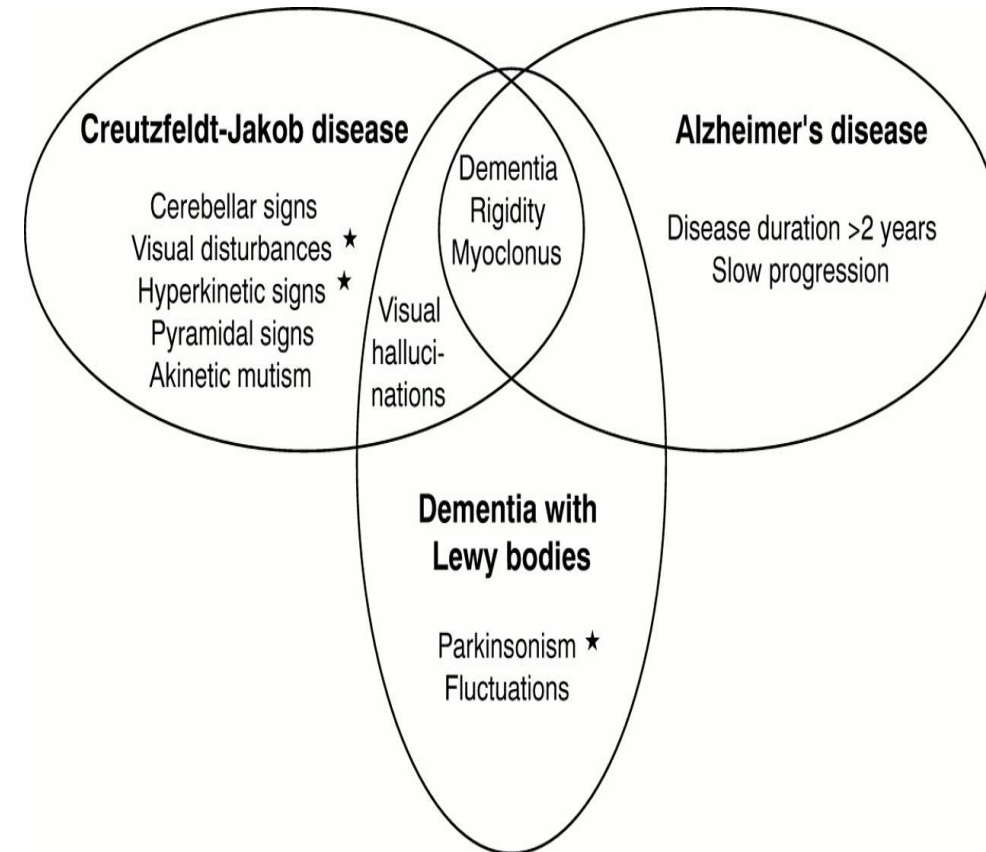

Myoclonus

- **Definition** : is a brief, involuntary **twitching** of a muscle or a group of muscles caused by **sudden muscle contractions** (positive myoclonus) OR **brief lapses of contraction** (negative myoclonus).
- Most patients (**90%**) with CJD exhibit **myoclonus** that appears at **various times** throughout the illness.
- Myoclonus **persists** during sleep, **Unlike** other involuntary movements.



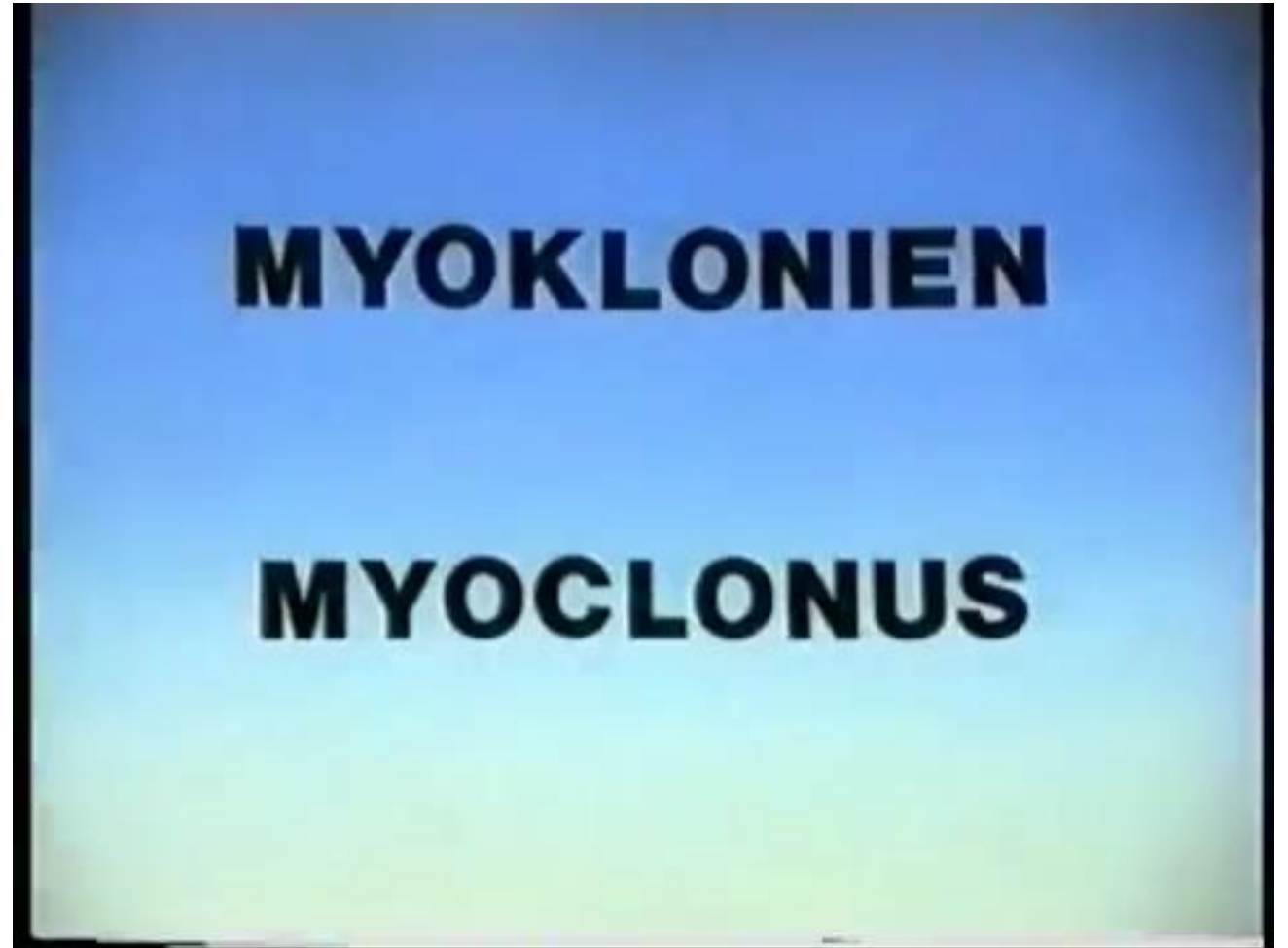

How is CJD diagnosed?

- **Electroencephalography (EEG)** can be particularly valuable because it shows a specific type of abnormality in major but not all types of CJD.
- **Magnetic resonance imaging (MRI)** has recently been found to be accurate in about 90 percent of cases.
- The **only way** to confirm a diagnosis of CJD is by **brain biopsy or autopsy**. In a brain biopsy, a neurosurgeon removes a small piece of tissue from the person's brain so that it can be examined by a **neuropathologist**.



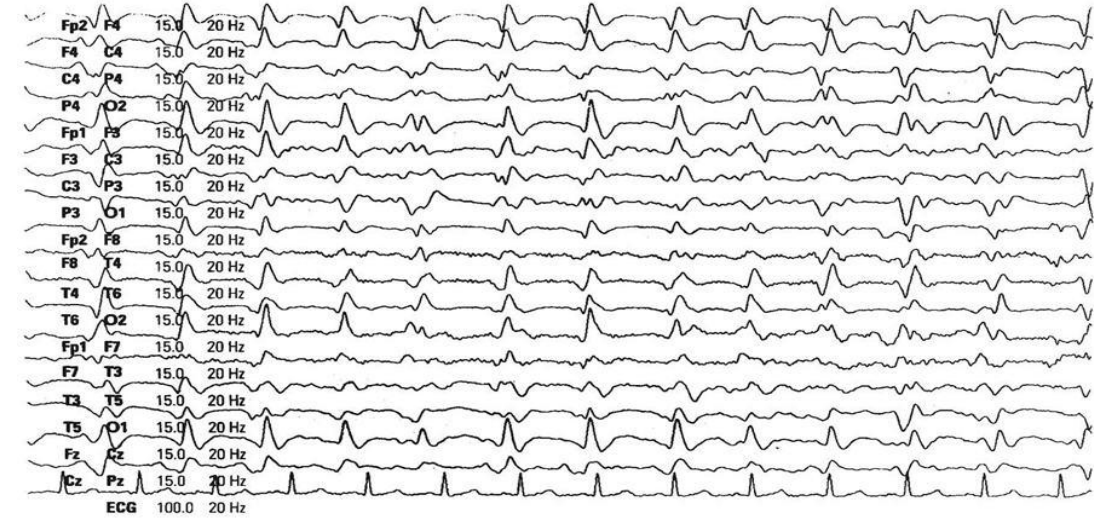

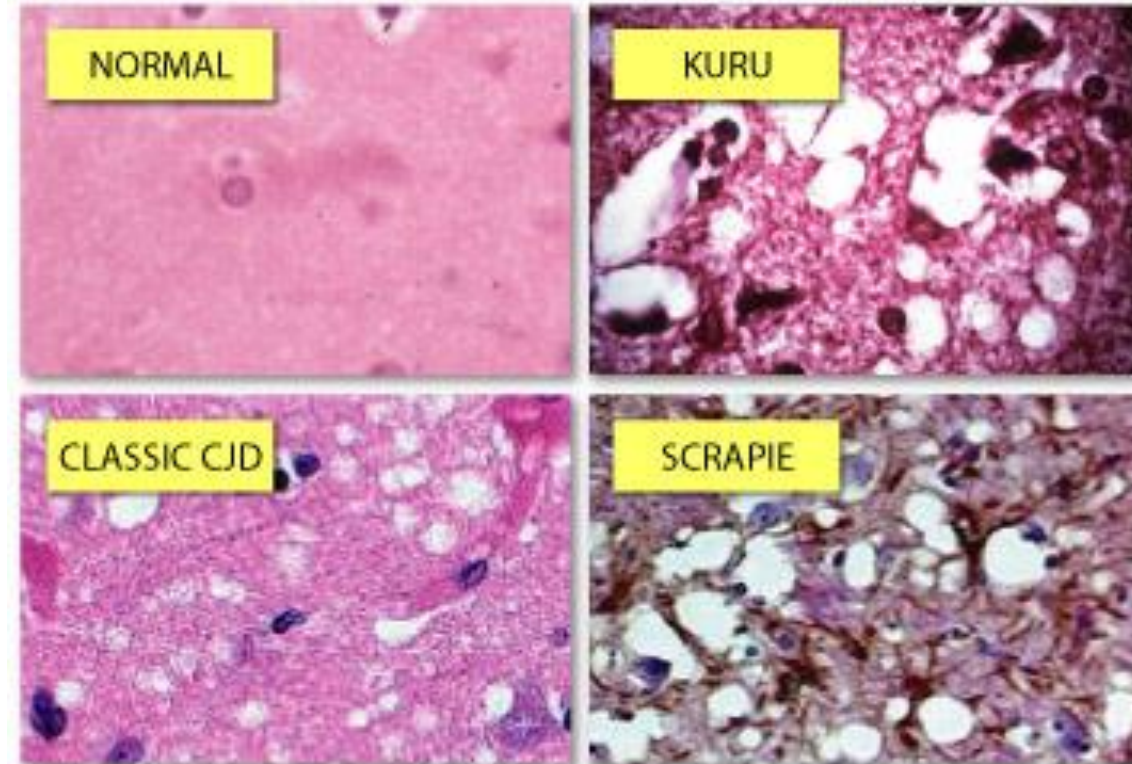

Treatment of CJD

- There is **no known cure** or effective treatment for CJD. However, medications can be used to treat some of the mental changes and personality abnormalities that occur. Treatment is usually focused on making patients comfortable and to help them function safely in their environment (**Palliative**).
- **Opiate drugs** can help relieve **pain** if it occurs, and the drugs **clonazepam** and **sodium valproate** may help relieve **myoclonus**.



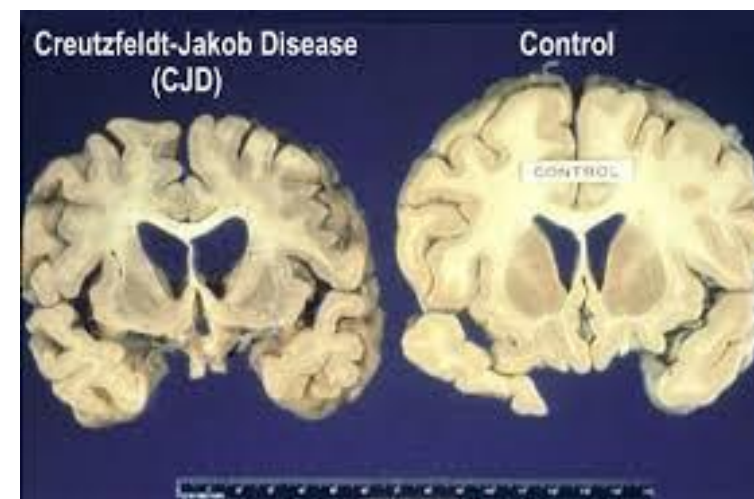

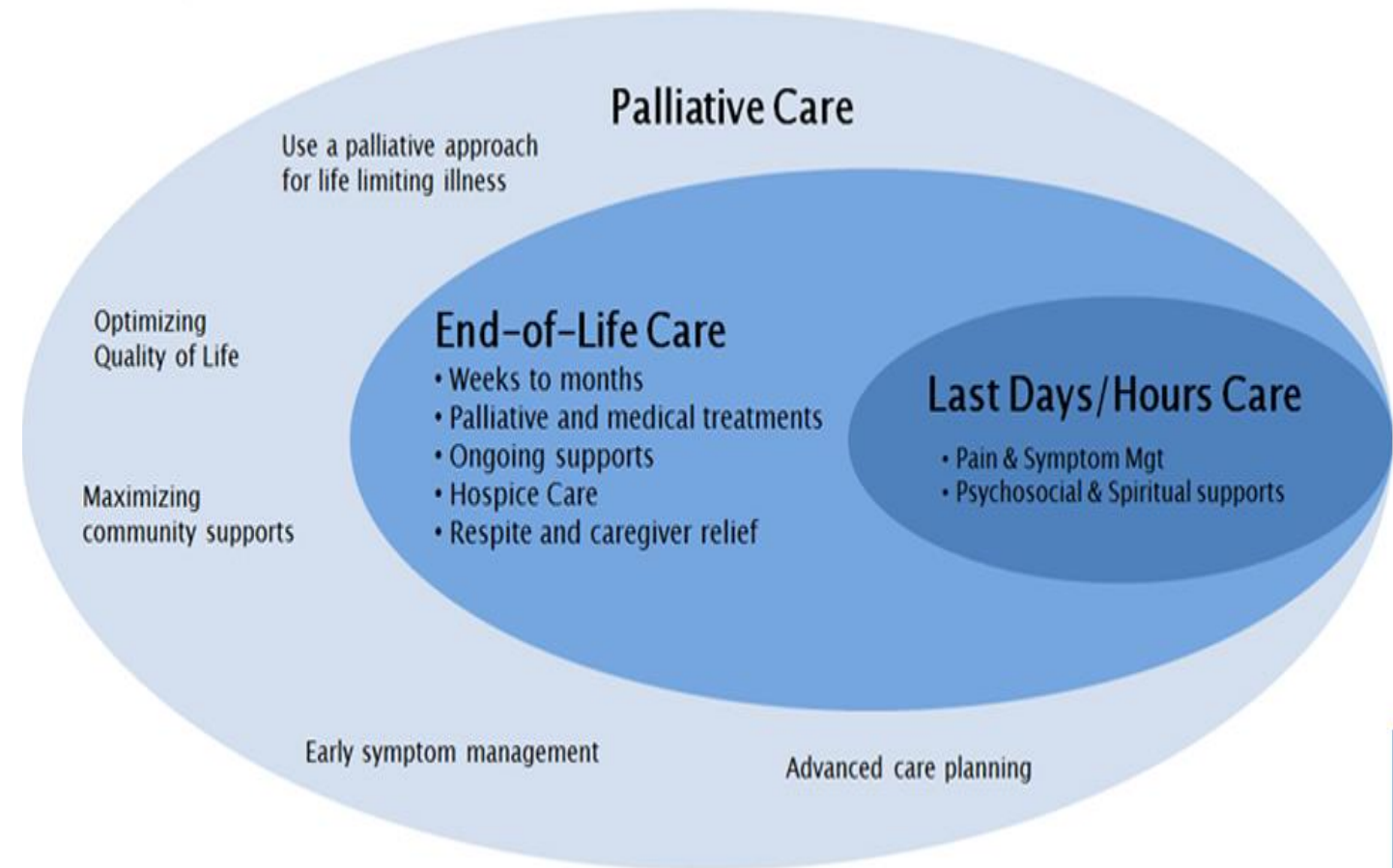

The spinal cord can be involved in infections as well (infectious myelopathies)

Myelitis arises from intrinsic infection and inflammation of the spinal cord.

Clinical manifestations depend on the exact level and **location within the cord**. The **herpesviruses and enteroviruses** are ubiquitous, accounting for a substantial number of viral myelitis cases.

Pyogenic epidural abscess, a cause of extrinsic cord compression, requires immediate recognition, because permanent neurologic deficits may develop within 36 hours of symptom onset

Treponema pallidum, the causative agent of **syphilis**, is a rare etiology of myelopathy in the 21st century.

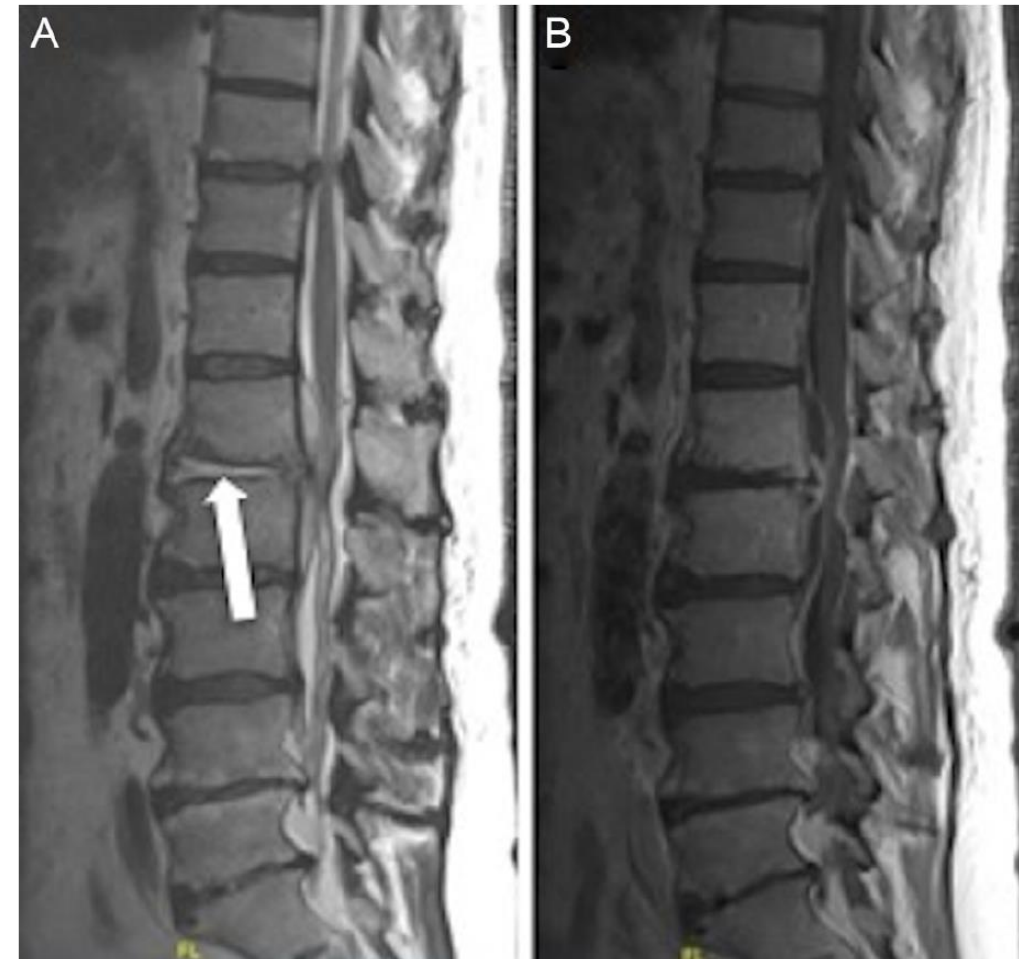

Figure 2 Discitis with associated ventral epidural abscess. Lumbar-sacral magnetic resonance image of a patient with diabetes mellitus who presented with acute on chronic low back pain, fevers, and weight loss. Sagittal T2 fluid-attenuated inversion recovery (FLAIR) imaging (A) and T1 postcontrast imaging (B) show high T2 signal within the L1-L2 intervertebral disc (arrow) and an associated ventral epidural fluid collection with peripheral enhancement. Blood cultures grew methicillin-sensitive *Staphylococcus aureus*.

Further reading:

- Oxford handbook of infectious diseases and microbiology-
Part4: Clinical syndroms
Chapter 19: Neurological infections
- Harrison's Infectious Diseases 3rd Edition
SECTION III Infections in organ systems
Chapter 36